# Case Report

# A CASE OF SPOROTRICHOSIS IN PATIENT VISITING MICROBIOLOGY LABORATORY IN BPKIHS

Gyawali N<sup>1</sup>, Amatya R<sup>1</sup>, Shrestha S<sup>1</sup>, Kumar A<sup>2</sup>, Agrawal S<sup>2</sup>, Khanal B<sup>3</sup>

- <sup>1</sup>Department of Microbiology, Nepal Medical college, Jorpati, Kathmandu, Nepal
- <sup>2</sup> Department of Dermatology, B P Koirala Institute of Health Sciences, Dharan, Nepal
- <sup>3</sup> Department of Microbiology, B P Koirala Institute of Health Sciences, Dharan, Nepal

#### INTRODUCTION

Sporothrix schenckii is a fungus known to cause infection of skin in the subcutaneous tissues. It is a dimorphic fungus found as hyphae with conidia (2 to 3ìm in diameter) at 25°C, and in cigarshaped yeast form (4 to 6ìm in diameter) in animal tissues at 37°C. <sup>1,2</sup> It is ubiquitous in nature and often found in rotting wood, dead plant materials, surface water, and occasionally, swimming pools. Human and animals almost always become infected through a cutaneous lesion.<sup>3</sup>

## **CASE REPORT**

This report describes a male of 18 yrs who has visited Dermatology out patient department with history of wound over right leg in anterior part over 3 years. The patient was from Taplejung, Nepal. There was no history of trauma and the wound developed from boil like lesion. Patient had already taken six months of anti-tuberculin treatment. Nature of wound was of 3x3 cm and covered with scab. There was no noticeable fresh pus discharge. There was a single erythematous vailaceous plaque of 3x5 cm in size of well defined margin, oval in shape present at middle 1/3rd of anterior aspect of right leg. The surface of the plaque has multiple erosion of irregular shape of the well defined margin with serous discharge. There was no active bleeding. Differential diagnosis made on this case were viz; lupus vulgaris, fixed type sporotrichosis and cutaneous leishmaniasis. Biopsy was taken and sent to laboratory for histopathologic finding and fungal culture.

Reports of pathology: Histopathological examination of the skin biopsy specimens showed non-caseous, well-formed granulomas, consistent with sarcoidosis. Staining for acid-fast bacilli, periodic acid–Schiff-positive bacilli and fungi was negative. Many fungal structures suggestive of S. schenckii was observed.

Reports of fungal culture: After 7 days of incubation at 37°C and 25°C in Brain heart infusion (BHI) blood agar and Saburouse detrose again (SDA) respectively, growth of fungus was noted. At 25°C, colonies were white, moist and glabrous, with a wrinkled and folded surface (Figure 1). Slide culture was done from growth. Lacto pheno catfon blue (LPCB) preparation from slide culture showed conidiophores at right angles from the thin septate hyphae. Conidia were formed in clusters as their arrangement suggesting a flower. Conidia were ovoid (3-6 x 2-3 um in size) and hyaline (Figure 2).

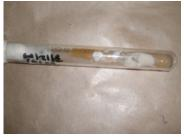

Figure 1: Culture growth of Sporothrix schenkii

Corresponding author: Mr. Narayan Gyawali

Department of Microbiology, Nepal Medical College

Jorpati, Kathmandu, Nepal Email: gyawali123@gmail.com Sunsari Technical College Journal, Volume 1, Issue 1, October 2012 ISSN 2091-2102

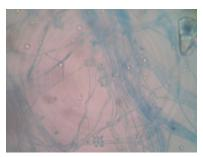

Figure 2: Morphology of Sprothrix schenkii in LPCB

On BHI blood agar at 37C, colonies were glabrous, white and yeast-like. On LPCB preparation these colonies showed spherical or oval budding yeast cells. All these features were suggestive of *Sprothrix schenckii*.

#### **Conclusion:**

Typical clinical presentations of lymphocutaneous sporotrichosis is characterised by involvement of lymphatics that drain primary site of inoculation and development of linear noduloulcerative secondary lesion along lymphatic . Lymph nodes become swollen and suppurate and connecting lymphatic channel becomes indurate and

form serpentine and cord-like. These features were absent in present case which delayed the proper treatment in time. So, in history of cutaneous lesion, fungal infection should also be kept in differential diagnosis and investigation for culture should be sent. This will help in proper and soon diagnosis and treatment. Fungal cultures also support the diagnosis of histo-pathological findings.

## REFERENCES

- 1. Kauffman, C. A. (1999). Sporotrichosis. Clinical Infectious Diseases, 29(2), 231-237.
- Mesa-Arango, A. C., Reyes-Montes, M. D. R., Pérez-Mejía, A., Navarro-Barranco, H., Souza, V., Zúñiga, G., & Toriello, C. (2002). Phenotyping and genotyping of Sporothrix schenckii isolates according to geographic origin and clinical form of sporotrichosis. Journal of Clinical Microbiology, 40(8), 3004-11.
- 3. Acha, P. N., & Szyfres, B. (2003). Bacterioses and Mycoses Zoonoses and Communicable Diseases Common to Man and Animals (3rd ed., pp. pp. 352-56.). Washington, D.C.: Pan American Health Organization.
- 4. Chander J. Textbook of medical Mycology. 3<sup>rd</sup> edn. Mehta Offset. India.2009.