Inflammatory Myofibroblastic Tumor of Lung – Computed Tomographic Features in 20 Patients

Ghimire P¹, Zhu L², Wu G²

¹Department of Radiology, Nepalgunj Medical College and Teaching Hospital Kohalpur, Banke, Nepal, ²Department of MRI, Zhongnan Hospital of Wuhan University, Wuhan, Hubei, 430071, PR China

Abstract

Aim: To study the salient characteristic computed tomographic findings of inflammatory myofibroblastic tumor of lung. Materials and methods: We retrospectively reviewed the CT examinations of twenty histopathologically confirmed cases of inflammatory myofibroblastic tumor of lung and analyzed the involvement, predominant location, pattern of presentation, shape, edge, pattern and degree of enhancement and any atypical findings in those cases. **Results**: Fourteen cases presented as pulmonary nodules among which twelve as solitary while two cases as multiple pulmonary nodules. Six cases presented as masses. The location was in the parenchyma of the lung among all cases except two masses that were predominantly mediastinal and endobronchial respectively. All nodules demonstrated mild enhancement except one nodule showed moderate and another one marked enhancement. Four masses demonstrated mild enhancement whearas one showed moderate and another marked enhancement. Pleural surface abutting was noticed in one nodule and two masses. Stippled calcification was present in one mass while necrosis was noticed in two other cases that presented as mass. Mass were associated with consolidation in one and as cavity in another case. Conclusion: Although diagnosis of inflammatory myofibroblastic tumor of lung cannot be confirmed radiologically, certain features as presence of nodules or masses that enhance mildly in a patient with equivocal clinical and radiological presentation warrants its inclusion in the differential diagnosis.

Keywords: Computed tomography, Inflammatory, Myofibroblastic

Introduction

Inflammatory pseudotumor of the lung is a benign entity which mimics other benign and malignant lesions of the lung. With etiology unknown, these tumors are rare in occurrence though they are the most common cause of solitary nodule or mass in children and adolescent with no any sex predilection. They are usually an incidental finding in majority of the cases while some present with clinical symptoms of cough, chest pain, fever and dyspnea. They are usually peripheral in location in the parenchyma with very few

presenting cases as mediastinal or endobronchial or endotracheal masses. The purpose of our study is to identify computed tomographic features inflammatory of myofibroblastic pseudotumors in 20 histopathologically confirmed cases which are useful in characterization of the lesions.

Correspondence to: Dr. Prasanna Ghimire, Department of Radiology, Nepalgunj Medical College and Teaching Hospital Kohalpur, Banke, Nepal E-mail- <u>drprasannaghimire@gmail.com</u>

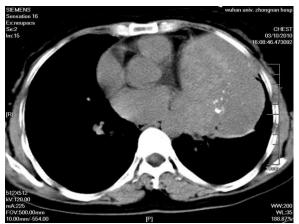

Fig 1a: Non-contrast enhanced CT scan demonstrates a lobulated homogeneous mass in the lower lobe of the left lung. Lesion is abutting the chest wall and demonstrates few calcifications.

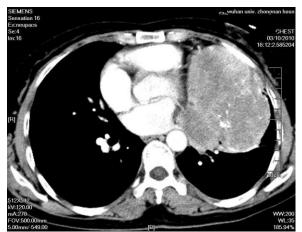

Fig 1b: Contrast enhanced CT scan demonstrates heterogeneous enhancement of the lesion.

Materials and methods

A retrospective review of pathological database from January 2004 through 2009 cases diagnosed revealed 33 with inflammatory pseudotumor of the lung. Of these cases, 23 cases had undergone chest CT at our department. We excluded three cases which did not have both the plain and contrast CT images. Among the twenty patients, 13 were male and 7 were female with a mean age of $38.9 \pm SD$ 11.66 years (range 16-61years). Fourteen patients were asymptomatic while three had presented with chest pain, one with cough, one case with

fever and weight loss and another case with hemoptysis.

Image Acquisition

CT scan was performed using Siemens Sensation 16-slice CT scanner, using 16x1.5 mm collimation and slice thickness of 3 mm from clavicular heads through both costophrenic angles. Contrast enhanced scans were taken 30 seconds after injecting 80ml of Isovue 300 via power injector at the rate of 2.5ml/sec.

Image Analysis

CT images were brought to the local PACS workstation and were analyzed for the involvement as - site (right upper, middle, lower lobe or left upper, lower lobe, lingual multifocal). predominant location or (parenchymal, mediastinal or endobronchial or combination), pattern of presentation (solitary pulmonary nodule. multiple pulmonary nodule, mass, consolidation, cavity), size (maximum dimension), shape (oval, round, lobular, irregular), edge (well defined or poorly defined), attenuation (homogeneous or heterogeneous), degree of enhancement (mild, moderate or marked) and any atypical findings (calcification, abutting pleura, necrosis, etc).

Results

1. Twelve cases presented as solitary pulmonary nodule with lesion location in the parenchyma of the lungs. Two cases presented as multiple pulmonary nodules. The mean maximum dimension of the nodules was 2.9 cm. Shape of the nodule was round in all cases except in one case which was oval. All nodules were with well circumscribed margins and homogeneous showed attenuation. All nodules mild enhancement except one which showed moderate and another one marked enhancement. One case showed nodule abutting the pleural surface.

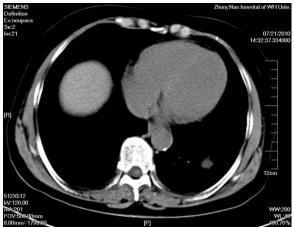

Fig 2a: Non- contrast enhanced CT scan demonstrates a homogeneous nodule in the left lower lobe.

2. Six cases presented as masses. One mass presented with consolidation while another with cavity. All cases had predominant lesion in the parenchyma except two cases which predominant had the lesion in the mediastinum and another endobronchial. The mediastinal lesion had extended to the parenchyma. The shape of the masses was round (1 case), lobulated (3 cases) and irregular (1 case). The attenuation was heterogeneous in five of them and homogeneous in one. All masses showed mild contrast enhancement except one which showed moderate and another marked enhancement. All but two of the masses were abutting the pleural surface. The masses ranged from 4.9 cm to 11.2 cm. One mass had internal calcification, while two masses had central necrosis.

Discussion

Inflammatory pseudotumors are rare quasineoplastic lesions with lungs being the most common site of involvement. They have propensity to mimic malignant lesions both clinically and radiologically thus posing diagnostic challenges. The overall incidence of IMT of the lung is reported to be 0.04%-1% of all tumors of the lung.¹ These tumors are seen in all age groups but are the most common primary tumor like lesion of the lung in children and adolescents. The mean

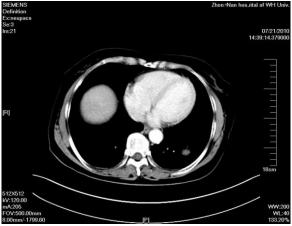

Fig 2b: Contrast enhanced CT scan shows mild enhancement of the nodule.

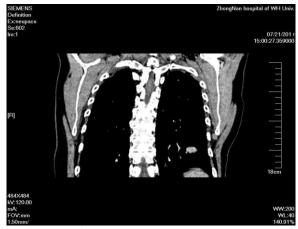

Fig 2c: Coronal MPR reconstruction demonstrates the nodule.

age of presentation in our case was 16 years which was higher to that of the reported literature. There seem to be no predilection to any particular sex though in our case there was male predominance which may not be significant due to the fewer number of cases.

Etiological mechanism of IMT is not well understood with several hypothesis proposed for the inflammatory changes attributable to a metabolic disturbance, organized cellular growth developing in association with pulmonary infection, viral origin or antigen– antibody interaction in relation to an agent which is no longer identifiable. Although a history of antecedent infection can be attributable in almost a third of the cases, cultures of the resected specimens are unable to demonstrate growth of any organisms.²

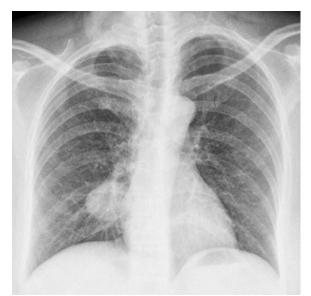

Fig 3a: Chest X-ray PA view demonstrates a round mass in the right lower lung field.

The condition is usually asymptomatic and identified incidentally in majority of the cases. Clinical symptoms may be related to location of the lesion as whether pulmonary, mediastinal or tracheobronchial region. Fourteen patients (70% of all cases) in our study had no any clinical symptoms related to the lesion. In those that were symptomatic the most common presenting symptom was chest pain.

Histopathologically, inflammatory pseudotumor includes spectrum а of myofibroblastic proliferation with varying infiltrate of inflammatory cells. Based on the predominant histopathological component, myofibroblastic inflammatory tumor of the lung has been classified into three sub types: organizing pneumonia type, fibrous histiocytoma type and lymphoplasmacytic type with considerable overlap among the three subtypes. These tumors are thought to organizing intraalveolar originate as pneumonia.³ These tumors demonstrate vimentin, muscle specific actin and focally desmin within the cytoplasm of the spindle cells depicting myofibroblastic differentiation. Various conditions that must be recognized and differentiated includes malignant lymphoma, lymphoid hyperplasia, pseudolymphoma, plasmacytoma, malignant fibrous histiocytoma, sarcomatoid carcinoma of the lung, sclerosing hemangioma, sarcoma, and/or nodular chronic pneumonitis.⁴

Although disease has been labeled as benign, certain quasineoplastic features have led some to speculate the true nature of the lesion. Demonstration of clonal abnormalities, ALK and p80 as well as certain chromosomal rearrangement as 2p23 in IMT are suggestive of neoplasm further supplemented by evidence of recurrence or distant metastasis thus warranting complete surgical resection. Some reports of transformation of sarcomatous these pseudotumors have been reported in the literature.

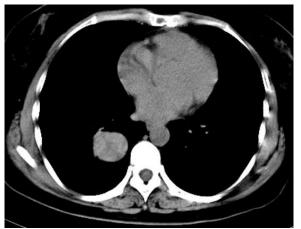

Fig 3b: Non-contrast CT in the same patient demonstrates the lesion.

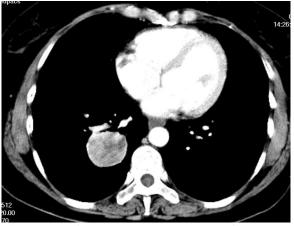

Fig 3c: Contrast enhanced CT scan demonstrates heterogeneous enhancement of the lesion.

Radiologic features of inflammatory pseudotumors of the lung does not correlate with the histological patterns and are much and non specific thus posing varied diagnostic challenge while differentiating from other benign and malignant lesions. The most common radiographic presentation is the presence of a well circumscribed solitary mass which have more predilection to involve the right side particularly the lower lobes.⁵ Lesions are predominantly peripheral in location with central lesions relatively uncommon. Multiple involvement as in one of our case is rare and present in fewer than 5 % of cases. Calcification is more frequently seen in children than in adults. The various calcification pattern of observed in inflammatory pseudotumor of the lung ranges from an amorphous, mixed or fine fleck like pattern to densely mineralized. At times, calcification is difficult to discern radiographically while can be depicted on CT Primary scan.⁶ involvement of the mediastinum or hilar structures are not a common features, we observed only one case which had predominant lesion in the mediastinum and with extension into the peripheral lung. Endobronchial or endotracheal involvement may lead to segmental consolidation or atelectasis as in case.⁷ one of our Invasion to the mediastinum. hilum or presence of lymphadenopathy is relatively rare as is the presence of pleural effusion. In our case, abutting the pleural surface was noted in three cases. Increased parenchymal density around the lesion has been noticed in some studies which are related to peribronchial patchy fibrosis distribution. with а peribronchial lymphoplasmacytic infiltrates and intraalveolar organization and edema. A poorly circumscribed lesion with spiculated margins causes difficulty in differentiating from malignant lesions^{8,9} Aggressive features of inflammatory pseudotumor have been reported which include vertebral destruction, vascular invasion.⁸

CT aids in the delineation of the geographical location of the lesion besides added value in

studying the internal characteristics of the lesions. In two of our cases, CT demonstrated central necrosis. CT by providing the anatomical details and lesions relation to surrounding structures or endotracheal. endobronchial helps extension in stratification of the management of such cases. CT guided biopsy is indispensable as a primary tool in the diagnosis of such cases. MRI features that have been described include a heterogeneous T1 signal which is slightly greater than that of skeletal muscle and also a characteristically high T2 signal. Lesions were seen to demonstrate diffuse heterogeneous enhancement on administration of gadolinium as contrast agent. Some studies have shown that inflammatory pseudotumor demonstrate high uptake of 18F-fluorodeoxyglucose (FDG) in FDG-positron emission tomography (PET). This finding in particular posed difficulty in differentiating from lung malignancies as carcinoma and sarcomas as well as other conditions including tuberculosis, fungal infection or rare entities like endometriosis¹⁰ that readily demonstrate vivid uptake. The radiological differential diagnosis of pseudotumor includes other causes of solitary pulmonary nodules or masses as primary neoplasm, metastasis, hamartoma, chondroma, sclerosing hemangioma, pulmonary granuloma. Inflammatory pseudotumor which are predominantly endobronchial usually need to be differentiated form carcinoid tumors.

Various schools of thought exist for the management of inflammatory pseudotumors recognizing its clinical complications or potential malignant transformation. Some advocate complete resection in all cases while others report complete remission by steroid or radiotherapy alone. Since the diagnostic value of needle aspiration or biopsy is questionable, resection in toto plays role not only in diagnosis but also has therapeutic benefit. Non-surgical treatment like radiotherapy and steroids have thus been reserved for the cases in the setting of incomplete surgical resection, tumor

Table 1: CT characteristics of the 20 cases of inflammatory myofibroblastic tumor of lungs											
Case	Age in yrs) / Sex	Clinical features	Site	Predominant location	Pattern	Dimension (maximum in cm)	Shape	Defined Edge	Atypical findings	Attenuation	Degree of enhancem- ent
1	32/M	Asymptomatic	LLL	Parenchymal	SPN	2.8	Round	Well	Abuts pleura	Homogeneous	Marked
2	46/F	Cough	RUL/ RML	Parenchymal	Mass	6.2	Wedge shaped	Poorly	Abuts pleura	Heterogeneous	Moderate
3	37/M	Chest pain	RUL	Parenchymal	SPN	2.3	Round	Well	None	Homogeneous	Mild
4	53/M	Chest pain	RUL	Parenchymal	SPN	1.8	Round	Well	None	Homogeneous	Mild
5	27/F	Asymptomatic	LLL	Parenchymal	SPN	1.3	Round	Well	None	Homogeneous	Mild
6	29/M	Asymptomatic	RUL	Parenchymal	MPN	2.9/ 1.8	Round	Well	None	Homogeneous	Mild
7	43/M	Asymptomatic	RLL	Parenchymal	Mass	4.9	Round	Well	None	Homogeneous	Mild
8	29/M	Asymptomatic	RUL	Parenchymal	SPN	2.6	Oval	Well	None	Homogeneous	Mild
9	16/M	Asymptomatic	RUL	Mediastinal/ Parenchymal	Mass	112	Round	Poorly	Necrosis, abuts pleura	Heterogeneous	Mild
10	26/M	Asymptomatic	RUL	Parenchymal	SPN	1.8	Round	Well	None	Homogeneous	Mild
11	32/F	Asymptomatic	RUL	Parenchymal	SPN	2.3	Round	Well	None	Homogeneous	Mild
12	48/F	Asymptomatic	RUL	Parenchymal	SPN	1.6	Round	Well	None	Homogeneous	Mild
13	61/M	Fever, weight loss	RUL	Parenchymal	Mass	5.2	Lobulated	Poorly	None	Heterogeneous	Mild
14	39/M	Asymptomatic	RUL	Parenchymal	SPN	1.8	Round	Well	None	Homogeneous	Mild
15	42/F	Asymptomatic	RUL	Parenchymal	SPN	1.1	Round	Well	None	Homogeneous	Moderate
16	37/M	Asymptomatic	RUL/ RML	Parenchymal	MPN	2.0/ 1.3	Round	Well	None	Homogeneous	Mild
17	36/F	Chest pain	LLL	Parenchymal	Mass	10.5	Lobulated	Well	Calcification	Heterogeneous	Mild
18	59/M	Asymptomatic	RUL	Parenchymal	SPN	2.4	Round	Well	None	Homogeneous	Mild
19	34/F	Asymptomatic	RUL	Parenchymal	SPN	2.7	Round	Well	None	Homogeneous	Mild
20	52/M	Hemoptysis	RML	Endobronchial	Mass Conso- lidation	9.2	Lobulated	Well	Necrosis	Heterogeneous	Marked

recurrence or when patient is unable to 6. Patel S, Shah D, Goswami K, Shah S, undergo surgery.¹¹ Shah P. Inflammatory pseudotumor of

To conclude, inflammatory pseudotumor poses a diagnostic challenge both clinically and radiologically with histopathological diagnosis mandatory in almost all cases. In equivocal lung lesions presenting as solitary nodules or masses especially in pediatric population, inflammatory pseudotumors should be kept in as a differential diagnosis.

References

- 1. Rossi SE, McAdams HP, Erasmus JJ, Sporn TA. A 63-year-old woman with a 2month history of dyspnea. Chest 2000; 117:1505-1507.
- Singh RS, Dhaliwal RS, Puri D, Behera D, Das A. Inflammatory pseudotumour of the lung: report of a case and review of literature. Indian J Chest Dis Allied Sci 2001;43:231-234.
- 3. Matsubara O, Tan-Liu NS, Kenney RM, Mark EJ. Inflammatory pseudotumors of the lung: progression from organizing pneumonia to fibrous histiocytoma or to plasma cell granuloma in 32 cases. Hum Pathol 1988;19:807-814.
- Sakurai H, Hasegawa T, Watanabe S, Suzuki K, Asamura H, Tsuchiya R. Inflammatory myofibroblastic tumor of the lung. Eur J Cardiothorac Surg 2004; 25:155-159.
- Agrons GA, Rosado-de-Christenson ML, Kirejczyk WM, Conran RM, Stocker JT. Pulmonary inflammatory pseudotumor: radiologic features. Radiology 1998;206 :511-518.

- Patel S, Shah D, Goswami K, Shah S, Shah P. Inflammatory pseudotumor of lung, a case report and review of literature. Indian Journal of Radiology and Imaging 2006;16:117-120.
- 7. Shapiro MP, Gale ME, Carter BL. Variable CT appearance of plasma cell granuloma of the lung. J Comput Assist Tomogr 1987;11:49-51.
- 8. Hedlund GL, Navoy JF, Galliani CA, Johnson WH, Jr. Aggressive manifestations of inflammatory pulmonary pseudotumor in children. Pediatr Radiol 1999;29:112-116.
- Kakitsubata Y, Theodorou SJ, Theodorou DJ, Nabeshima K, Kakitsubata S, Friedman PJ. Myofibroblastic inflammatory tumor of the lung: CT findings with pathologic correlation. Comput Med Imaging Graph 2007; 31:607-613.
- 10. Huellner MW, Schwizer B, Burger Iet al. inflammatory pseudotumor of the lung with high FDG uptake. Clin Nucl Med 2010;35:722-723.
- 11. Cerfolio RJ, Matthews TC. Resection of the entire left mainstem bronchus for an inflammatory pseudotumor. Ann Thorac Surg 2005;79:2127-2128.