Outcomes of surgical excison of mass in the eloquent areas of brain : A prospective study at National **Academy of Medical Sciences, Bir Hospital**

Subodh Gautam¹, Sushil Mohan Bhattarai², Prabhat Jha³, Binit Kumar Jha⁴, Namrata Khadka⁵ Kumar Paudel⁶, Bikesh Khambu⁷, Rajendra Shrestha⁸, Prakash Bista⁹, Rajiv Jha¹⁰ 1,2,3,4,5,6,7,8,9,10 National Neurological Referral Center, National Academy of Medical Sciences

Date of acceptance: 30th December 2022 Date of submission: 4th August 2022 Date of publication: 30th January 2023

Abstract

Introduction: The treatment of choice for high and low-grade gliomas is primarily surgical resection, many gliomas of highly eloquent cortical regions still are not operated because of the impending risk of surgery-related deficits. Tumors of eloquent areas like sensorial, motor and language cortex need to be operated carefully so that the symptoms don't worsen after surgery. However, Intra operative computerized tomography (IOCT), neuronavigation including optical as well as EM (electromagnetic), Neuromonitoring, stereotaxy and awake surgery increase safety, which allows resection of most of these tumors with a considerably low rate of new deficits postoperatively.

Materials and Methods: Between 2021 and 2022, a consecutive series of 30 patients who had undergone surgery for tumors on eloquent area of brain, at National Neurosurgical Referral Center (NNRC), National Academy of Medical Sciences (NAMS), Bir hospital were included in this study. Ethical approval was taken from Institutional review board (IRB) of NAMS for the study. Preoperative functional MRI, DTI scan that revelead mass in eloquent brain areas were evaluated. The preformed proforma was used to collect the data including preoperative karnofsky performance score, age, gender, clinical. Manifestations, size and location of tumor, degree of resection, pathological grade. Patient are followed postoperatively for 3 months and postoperative KPS, morbidity and mortality was recorded. SPSS version 22 was used for statistical analysis..

Results: Out of these 30 lesion were 13 (43.3%) were WHO grade IV, 5 (16.6%) were WHO grade III astrocytoma, 3 (10%) were WHO grade III oligodendroglioma, 2 (6.6%) were WHO grade II astrocytoma, 4 (13.3%) were WHO grade I astrocytoma, 2 were tuberculoma and 1 was cavernoma. Majority of the patients (70%) (n=21 out of 30) presented with seizures. The mean age of the patient was 41.7 years (ranging from 21-71 years). Male predilection was observed accounting 60 % of the cases.

Conclusion: The surgery of eloquent areas of brain though carries the risk of increased post operative neurological deficit, with assistance of advanced technology and experienced surgeons it still feasible option especially for young patients with good karnosky score and low grade tumors which has improved overall survival.

Key words: Eloquent, Neurosurgery, Outcome

Access this article online



Introduction

Surgery is an important part of multimodal therapy in the treatment of high- and low-grade gliomas however resection of infiltrative tumor in eloquent brain areas remains a neurosurgical challenge.[1-4] The extend of resection of tumor has been shown to impact the quality of life and median overall as well as progression free survival rate.^[1, 3-5] The tumors of eloquent areas like sensorial, language and motor cortex need to be operated carefully in order to prevent the post-surgical worsening of symptoms. An awake craniotomy may be performed for

Copyright © 2022 Nepalese Society of Neurosurgeons (NESON)

ISSN: 1813-1948 (Print), 1813-1956 (Online)



() S This work is licensed under a Creative Commons Attribution-Non Commercial 4.0 International License.

Nepal Journal of Neuroscience, Volume 19, Number 4, 2022

Gautam et al

the lesions involving language cortex, to assess language functions intraoperatively. [6-9] The resection of tumors in functional areas carries high risk of postoperative functional deficit which limits the extend of resection. In order obtain gross total resection with functional preservation, multiple modalities are utilized to examine, visualize and monitor anatomy and function pre-surgically and during resection.[10-15] Careful selection of multimodal setup, Preoperative functional MRI, intraoperative CT scan and awake surgery may help in increasing the safety and possibility of resection with postoperative new deficits in acceptable range.¹⁶ In our center we use intraoperative neuromonitoring ,awake craniotomy and intraoperative CT scan while performing surgery of eloquent area. This is a prospective analysis of patient who presented with tumors in eloquent areas of brain and their outcomes following craniotomy and tumor excision.

Materials and Methods

Between 2021 and 2022, a consecutive series of 30 patients who had undergone surgery for tumors on eloquent area of brain, at National Neurosurgical Referral Center (NNRC), National Academy of Medical Sciences (NAMS), Bir hospital were included in this study. Ethical approval was taken from Institutional review board (IRB) of NAMS for the study. The preformed proforma was used to collect the data including preoperative karnofsky performance score, age, gender, clinical. Manifestations, size and location of tumor, degree of resection, pathological grade. Patient are followed postoperatively for 3 months and postoperative KPS, morbidity and mortality was recorded. SPSS version 22 was used for statistical analysis. The nominal data are represented as bar or charts.

Results

Majority of the patients in this study (70%) (n=21 out of 30) presented with seizures and a normal neurological examination, 8 patients (26.6%) presented with hemiparesis and speech difficulty in five cases (16.6%) (fig: 1.2). The mean age of the patient was 41.7 years (ranging from 21-71 years). Male predilection accounting 60% (n=18) of the total cases was found among the presenting cases (fig: 1.1).

Neuropsychological evaluation using showed that all the patients were right handed. Pre-operative MRI showed a tumour involving the supplementary motor area (SMA) in 3 and primary motor area in 6 case (non-dominant) and 3 patient with lesion in left Primary motor area, the primary somatosensory area in 6 cases (4 right 2 left), left dominant temporal lobe in 2 cases and non dominant in one case whereas left frontal lobe was involved in 3 three patients, left thalamic mass in 2 cases, right thalamic mass in 1 case._

A preoperative motor deficit was present in 8 patients (26.6%). Median Karnofsky Performance Scale (KPS) was 90 (ranging from 40 - 100%). 18 patients (60%) were male and 12 (40%) were female. 12 tumors (40%) were in the dominant hemisphere. Depending upon the neurophysiological status and location of lesion based on dominance 10 patient were subjected for awake craniotomy.

4 patients (13.3 %) underwent stereotactic biopsy, 10 (33.33%) patients treated with awake craniotomy and 6 (20 %) were treated by neuronavigation guided biopsy. Intraoperative ct scan was done for 16 patients (fig: 1.4). One patient suffered from increased dysphasia after surgery and improved completely within 1 month where as one patient had permanent broca's aphasia with pre-op speech difficulty and lesion in right inferior frontal lobe. 8 patients experienced postoperative deterioration of motor power, two of them had normal motor power preoperatively and developed weakness following operation that improved on the seventh day postoperatively and the remaining six patients were known to have preoperative weakness which neither improved nor deteriorated Post Operatively. No obvious deficit was noted in other patient except in a patient with right parietal mass, cortical sensory loss was noted in first 15 days. One patient had seizure during dural coagulation under LA based navigation biopsy and Two patients had seizure in 2nd POD pertaining to increase in vasogenic edema following surgery. One patient with right frontal mass, developed contralateral monoparesis which resolved on its own. Dysphasia was improved in patient with awake craniotomy. There was one mortality following thalamic mass biopsy with sudden deteriorating GCS and herniation.

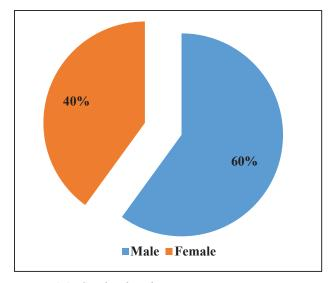

Figure 1.1: Gender distribution

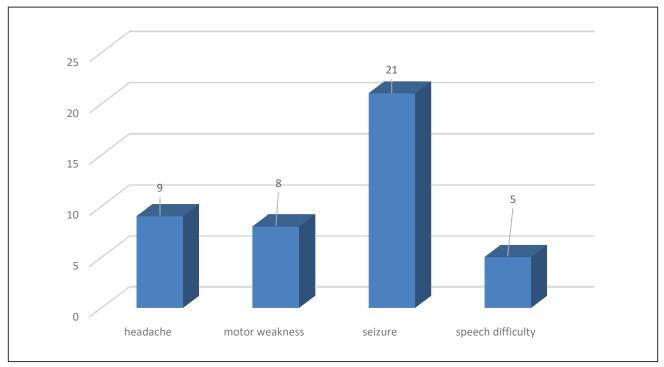

Outcomes of surgical excison of mass in the eloquent areas of brain : A prospective study at National Academy of ...

Figure 1.2: Clinical presentation

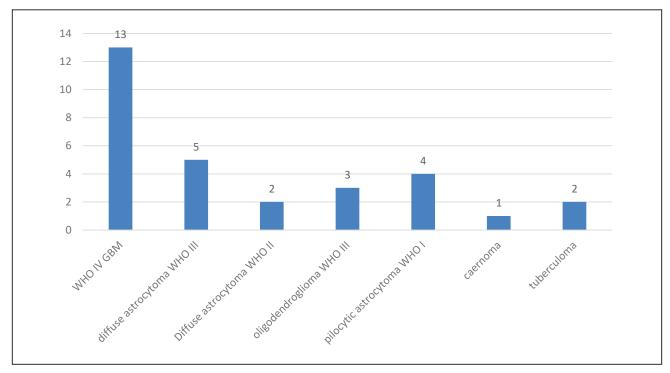

Figure 1.3: Histological diagnosis

Gautam et al

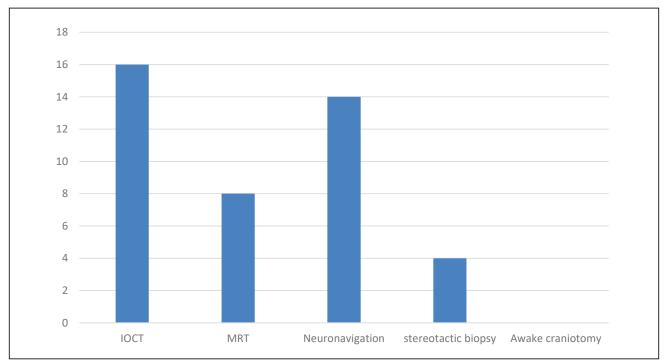

Figure 1.4: Modalities used

Discussion

The basic advantages of awake craniotomy, neuronavigation, intraoperative neuromonitoring and intra operative CT as reported in the literature was realized in our cases as well as with minimal morbidity and no mortality in patient undergoing craniotomy and excison of mass in eloquent areas. ^[18,19]

Our findings is consistent with the study by Satoer et al. in which fourty five patients after resection and long-term follow up also suggested possibility of surgical resection of gliomas without major longterm cognitive dysfunction.⁶

The use of intraoperative neurophysiological monitoring (IONM), enables the identification and preservation of functionally defined, but anatomically ambiguous, cortico-subcortical structures through mapping and monitoring techniques.²¹

We performed 30 surgeries in eloquent areas with the use of intraoperative neuromonitoring and intraoperative CT scan and the postoperative functional deficit was observed in only 2 cases. Our study shows that even while preforming surgery in eloquent brain areas, disability can be minimized with the use of recent neuromonitoring tools and subtotal excison to preserve function which is similar to the findings by Laws et al.⁵

Most of the cases in our study is glioblastoma which is a very aggressive tumors and on itself caries a poor prognosis however one could increase the overall disability free survival with safe sugery with use of monitoring tools like MEP, SEP. The advances in stereotactic biopsy has made it possible to make histopathological diagnosis even in patient with poor karnofsky score and in avoiding unnecessary craniotomies. In this study 4 patient had undergone stereotactic biopy from deep seated mass in eloquent brain region and without postoperative neurological deficits,

Conclusion

Our results showed that tumour judged as nonresectable are potentially eligible for surgical resection. A multimodal approach utilizing neuromonitoring, neuronavigation, intra operative CT guidance and awake craniotomy helps in achieving a high extent of resection with good post operative functional outcomes.

References

- Yordanova YN, Moritz-Gasser S, Duffau H. Awake surgery for WHO Grade II gliomas within "noneloquent" areas in the left dominant hemisphere: toward a "supratotal" resection. Journal of neurosurgery. 2011 Aug 1;115(2):232-2.
- Stummer W, Pichlmeier U, Meinel T, Wiestler OD, Zanella F, Reulen HJ: Fluorescence-guided surgery with 5-aminolevulinic acid for resection of malignant glioma: a randomised controlled multicentre phase III trial. Lancet Oncol. 2006, 7 (5): 392-401. 10.1016/ S1470-2045(06)70665-9.

Outcomes of surgical excison of mass in the eloquent areas of brain : A prospective study at National Academy of ...

- Stummer W, Reulen HJ, Meinel T, Pichlmeier U, Schumacher W, Tonn JC, Rohde V, Oppel F, Turowski B, Woiciechowsky C, et al: Extent of resection and survival in glioblastomamultiforme: identification of and adjustment for bias. Neurosurgery. 2008, 62 (3): 564-576. 10.1227/01.neu.0000317304.31579.17.
- Soffietti R, Baumert BG, Bello L, von Deimling A, Duffau H, Frenay M, Grisold W, Grant R, Graus F, Hoang-Xuan K, Guidelines on management of low-grade gliomas: report of an EFNS-EANO Task Force. Eur J Neurol. 2010, 17 (9): 1124-1133. 10.1111/j.1468-1331.2010.03151.x.
- Laws ER, Taylor WF, Clifton MB, Okazaki H: Neurosurgical management of low-grade astrocytoma of the cerebral hemispheres. J. Neurosurg. 1984, 61 (4): 665-673. 10.3171/jns.1984.61.4.0665.
- Satoer D, Visch-Brink E, Smits M, et al. Longterm evaluation of cognition after glioma surgery in eloquent areas. J. Neurooncol. 2014;116(1):153–160
- Veeravagu A, Jiang B, Ludwig C, Chang SD, Black KL, Patil CG. Biopsy versus resection for the management of low-grade gliomas. Cochrane Database Syst Rev 2013;4:CD009319
- Vassal M, Rigau V, de Champfleur NM, Duffau H. Surgical management of diffuse low-grade gliomas associated with other intracranial diseases. ActaNeurochir (Wien) 2014;156(2): 339–347
- 9. Shields LB, Choucair AK. Management of low-grade gliomas: a review of patient-perceived quality of life and neurocognitive outcome.World Neurosurg 2014;82(1-2):e299–e309
- Penfield W, Boldrey E: Somatic motor and sensory representation in the cerebral cortex of man as studied by electrical stimulation. Brain. 1937, 60: 389-443. 10.1093/brain/60.4.389.
- 11. Krings T, Buchbinder BR, Butler WE, Chiappa KH, Jiang HJ, Cosgrove GR, Rosen BR: Functional magnetic resonance imaging and transcranial magnetic stimulation: complementary approaches in the evaluation of cortical motor function. Neurology. 1997, 48 (5): 1406-1416. 10.1212/WNL.48.5.1406.
- 12. Kombos T, Suess O, Funk T, Kern BC, Brock M: Intraoperative mapping of the motor cortex during surgery in and around the motor cortex. ActaNeurochir (Wien). 2000, 142 (3): 263-268. 10.1007/s007010050034.

- Krieg SM, Buchmann NH, Gempt J, Shiban E, Meyer B, Ringel F: Diffusion tensor imaging fiber tracking using navigated brain stimulation-a feasibility study. ActaNeurochir (Wien). 2012, 154 (3): 555-563. 10.1007/s00701-011-1255-3.
- 14. Krieg SM, Shiban E, Buchmann N, Gempt J, Foerschler A, Meyer B, Ringel F: Utility of presurgical navigated transcranial magnetic brain stimulation for the resection of tumors in eloquent motor areas. J Neurosurg. 2012, 116 (5): 994-1001. 10.3171/2011.12.JNS111524.
- Krieg SM, Shiban E, Droese D, Gempt J, Buchmann N, Pape H, Ryang YM, Meyer B, Ringel F: Predictive value and safety of intraoperative neurophysiological monitoring with motor evoked potentials in glioma surgery. Neurosurgery. 2012, 70 (5): 1060-1071. 10.1227/NEU.0b013e31823f5ade.
- Krieg, S.M., Schnurbus, L., Shiban, E. et al. Surgery of highly eloquent gliomas primarily assessed as nonresectable: risks and benefits in a cohort study. BMC Cancer 13, 51 (2013). https://doi.org/10.1186/1471-2407-13-51
- Harris test of Lateral Dominance. Manual of Directions for Administration and Interpretation. New York: Psychological Corporation, 1947
- Orringer DA, Golby A, Jolesz F. Neuronavigation in the surgical management of brain tumors: current and future trends. Expert review of medical devices. 2012 Sep 1;9(5):491-500.
- 19. Barbagallo GM, Certo F, Di Gregorio S, Maione M, Garozzo M, Peschillo S, Altieri R. Recurrent highgrade glioma surgery: a multimodal intraoperative protocol to safely increase extent of tumor resection and analysis of its impact on patient outcome. Neurosurgical Focus. 2021 Jan 1;50(1):E20.
- 20. Nossek E, Matot I, Shahar T, Barzilai O, Rapoport Y, Gonen T, Sela G, Korn A, Hayat D, Ram Z. Failed awake craniotomy: a retrospective analysis in 424 patients undergoing craniotomy for brain tumor. Journal of neurosurgery. 2013 Feb 1;118(2):243-9.
- Giampiccolo D, Nunes S, Cattaneo L, Sala F. Functional Approaches to the Surgery of Brain Gliomas. Adv Tech Stand Neurosurg. 2022;45:35-96.