DOI: https://doi.org/10.3126/njdvl.v21i2.56528

Pyoderma Gangrenosum with Neurofibromatosis: Understanding a Possible Relationship and Identifying Risk with Immunosuppressants

Mihika Noronha¹, Vijay Aithal¹

¹Department of Dermatology, St. John's Medical College and Hospital, Bangalore, India

Abstract

Association of pyoderma gangrenosum with neurofibromatosis is extremely rare; only one case has been reported so far. We present one such patient, who also developed bone marrow suppression after treatment with Azathioprine, and reported an acute onset of Telogen Effluvium. The rare association of these two seemingly unrelated conditions and the need to be vigilant about the possibility of myelosuppression with azathioprine presenting as sudden onset, severe alopecia is highlighted.

Key words: Azathioprine, Neurofibromatosis, Pyoderma Gangrenosum, Telogen Effluvium

Introduction:

N eurofibromatosis is a neuro-cutaneous disorder with multi-system involvement. Pyoderma Gangrenosum is an ulcerative disease classified under neutrophilic disorders. Though idiopathic most often, it can be associated with other collagen vascular diseases like Rheumatoid arthritis and malignancies like leukemias and lymphomas. Association of these two seemingly contrasting and unrelated conditions is extremely rare, with only one report in literature so far.1 Our patient was one such, who also developed bone marrow suppression after treatment with Azathioprine. He presented with an acute onset of Telogen Effluvium after two weeks of starting treatment. The probable pathway leading to the rare association is being discussed, and the need to be vigilant about the possibility of myelosuppression with Azathioprine in these patients is highlighted.

Case report:

A 44-year-old male patient presented with multiple non-healing ulcers over his right leg for 1 month. Three months before the presentation patient had developed two blisters which broke down to form ulcers over his right leg. There was no history of trauma. In view of

Funding: None
Conflict of Interest: None

Corresponding Author:

Dr. Vijay Aithal Professor and Head, Dept. of Dermatology St. John's Medical College and Hospital, Bangalore-34 ORCID: 0000-0002-7998-4959

E-mail: vijay.a@stjohns.in

had healed after split skin grafting (SSG) and perforator ligation, the same procedure was attempted on the right leg a month ago. Seven days after discharge, the patient noticed blisters which burst to reveal ulcers at the margins of the SSG and perforator ligation sites which progressively increased in size to 5 x 5 cm. The surgeons debrided the ulcers and put him on Amikacin, Amoxycillin + Clavulanate. However, since there was no improvement, a dermatology consultation was sought. There was no history of gastrointestinal complaints, joint pains, weight loss, decreased appetite, recurrent infections or bleeding manifestations. There was a history of painless swelling on the skin since the age of 15 which had not been evaluated. On further probing there was no history of consanguinity or no similar history in the family.

a past history of venous ulcers, in the other leg that

On examination, there were three ulcers of approximately 3x3 cm around the graft site on the posterior aspect of the right leg and one ulcer of size 5x5 cm on the medial aspect of the right leg. The ulcers were oval in shape with well-defined, undermined,

Date of Submission: 25th June 2023 Date of Acceptance: 30th August 2023 Date of Publication: 1st October 2023

How to cite this article

Noronha M, Aithal V. Pyoderma Gangrenosum with Neurofibromatosis: Understanding a possible relationship and identifying risk with immunosuppressants. NJDVL 2023;21(2): 35-38. https://doi.org/10.3126/njdvl.v21i2.56528



Licensed under CC BY 4.0 International License which permits use, distribution and reproduction in any medium, provided the original work is properly cited.

violaceous borders with surrounding erythema. The base of the ulcers were covered with red exuberant granulation tissue and pus. These ulcers were distinctively suggestive of Pyoderma Gangrenosum (Fig 1).

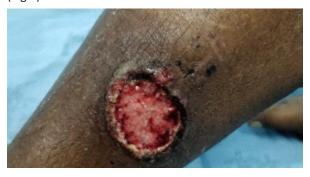

Fig.1 Pyoderma Gangrenosum ulcer over medial aspect of right leg

Insignificant regional lymphadenopathy was noted. Pathergy test with an insulin syringe and normal saline was done, it showed a 2x2 mm skin-coloured papule at injection site.

Multiple soft to firm subcutaneous swellings suggestive of neurofibromatosis were noted (Fig 2).

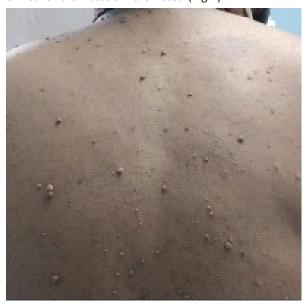

Fig.2. Multiple pedunculated Neurofibroma over upper and lower back

Patient had axillary freckling (Crowe's sign), Lisch nodules and palmoplantar freckling. Neurological and audiological examination was normal. There was no evidence of optic glioma or bony dysplasia. Other systems including skeletal (sphenoid,long bones and vertebra), renal and cardiac were within normal limits. Clinically, there was no evidence of internal malignancy. The patient's total count and other blood investigations including biochemical profile were within normal limits. Serology for Hepatitis B and C and HIV-1 and 2 were negative. The wound swab initially grew Enterobacter cloacae which resolved on treatment with intravenous Ciprofloxacin 400mg twice daily and Clindamycin 600mg thrice daily for seven days. Repeat cultures were negative. He also received Colchicine 0.5 mg twice daily.

An incison biopsy of the ulcer edge showed ulceration covered by granulation tissue and fibropurulent exudate. Marked mixed inflammatory infiltrate with neutrophilic micro abscess formation and ill-formed macrophage clusters were noted (Fig 3).

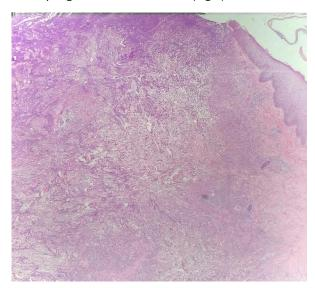

Fig 3. Histopathology of the ulcer edge(H&E section) at 40 $\rm X$ magnification

Our patient hence fulfilled Maverakis criteria for Pyoderma Gangrenosum (Table 1) and National Institutes of Health (NIH) criteria for neurofibromatosis type 1 (Table 2).

Table 1: Pyoderma Gangrenosum- Maverakis criteria ² in our patient	
Major criteria	
Biopsy from the ulcer edge showing neutrophilic infiltrate	Present
Minor criteria	
Exclusion of infection	Present
Positive pathergy	Present
History of inflammatory bowel disease or inflammatory arthritis	Absent
History of papule, pustule, or vesicle ulcerating within 4 days of appearing	Present
Peripheral erythema, undermining border, and tenderness at ulceration site	Present
Multiple ulcerations, at least 1 on anterior lower leg	Present
Cribriform or "wrinkled paper" scar(s) at healed ulcer sites	Present
Decreased ulcer size within 1 month of initiating immunosuppressive medication(s).	Present

Table 1. Pyoderma Gangrenosum- Maverakis criteria

Table 2: Neurofibromatosis Type 1- National Institutes of Health(NIH) criteria ³ in our patient	
6 or more café-au-lait macules (>0.5 cm in children or >1.5 cm in adults)	Absent
2 or more cutaneous/subcutaneous neurofibromas or one plexiform neurofibromas	Present
Axillary or groin freckling	Present
Optic pathway glioma	Absent
2 or more Lisch nodules (iris hamartomas seen on slit lamp examination)	Present
Bony dysplasia (sphenoid wing dysplasia, bowing of long bone ± pseudarthrosis)	Absent
First degree relative with NF1	Absent

Table 2: Neurofibromatosis Type 1- National Institutes of Health (NIH) Criteria

Patient was given Injection Dexamethasone 4mg three times daily, along with Azathioprine 50 mg twice daily. After three weeks, ulcers seemed to be healing well (Fig 4).

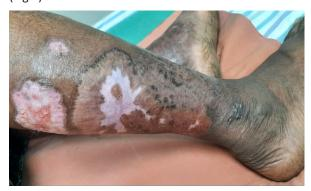

Fig 4. Almost completely healed ulcers in 3 weeks

He however complained of sudden onset diffuse hair loss (Fig 5).

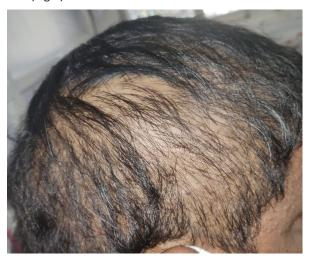

Fig 5. Sudden onset alopecia following Azathioprine

Trichogram showed almost 50% of the hairs to be in telogen phase. This prompted us to consider this as an early marker of myelotoxicity. Investigations showed a significant drop in total leucocyte and platelet counts. Hence, Azathioprine was immediately stopped. Patient refused admission and further investigations, citing financial constraints. He did not come for follow-up subsequently.

Discussion:

Pyoderma Gangrenosum is a neutrophilic dermatosis, often associated with other conditions like Rheumatoid arthritis, Ulcerative colitis, malignancies like acute Myelocytic Leukemia. There is only one case report of Pyoderma Gangrenosum in association with Neurofibromatosis reported so far.¹ Both Pyoderma Gangrenosum and Neurofibromatosis can be associated with an underlying malignancy.^{4,5} While looking at the possible aetiology, JAK pathway appears to be common in the pathogenesis of both Pyoderma Gangrenosum and Neurofibromatosis. A mutation affecting Janus kinase (JAK) 2, a non-receptor tyrosine kinase involved in signalling via several cytokines, including the granulocyte monocyte colony-stimulating factor (GMCSF) receptor family, has been reported in Pyoderma Gangrenosum.⁶ Neurofibromin 1 (encoded by the NF1 gene) downregulates RAS activation. Neurofibromatosis type 1 has a loss of function mutation in NF1 and has a 200 to 500-fold increased risk of juvenile Myelomonocytic leukaemia. Leukaemia cells from patients with juvenile Myelomonocytic leukaemia display hypersensitivity to certain cytokines, such as granulocyte-macrophage colony-stimulating factor. The granulocyte-macrophage colony-stimulating factor receptor utilizes pre-associated JAK2 to initiate signals after ligand binding. JAK2 subsequently activates STAT5, among other downstream effectors. Although STAT5 is thought to mediate growth factor signalling in myeloid leukaemia, the contribution of STAT5 to the development of hyperactive RASinitiated myeloproliferative disease has not been well described.7

Diffuse non patterned alopecia is considered to be a hallmark indicator of myelosuppression. There is mutation in the TPMT and NUDT 15 genes, which affect the metabolism of purine analogues like Azathioprine.⁸ Our patient showed Telogen effluvium, which on investigation revealed leukopenia and anaemia. Even though TPMT genes did not show any mutation, we could not perform NUDT 15 gene analysis, since it was not available. Whether this was the cause of myelosuppression after Azathioprine, in the background of Neurofibromatosis, needs to be further explored.

Conclusion:

Apparently unrelated dermatoses such as Neurofibromatosis and Pyoderma Gangrenosum can co-exist and share a common pathway related to JAK2 and GMCSF. Such patients should be followed up regularly for malignancy. Such patients could be prone to other gene mutations, and could develop serious adverse effects of metabolism of chemotherapeutic drugs.

References

- Johnson JL, West DA, Haggstrom AN. Pyoderma Gangrenosum Associated with an Aseptic Splenic Abscess in a Patient with Neurofibromatosis. Pediatr Dermatol. 2015;32(1):113-7. https://doi.org/10.1111/pde.12129
- Maverakis E, Ma C, Shinkai K, Fiorentino D, Callen JP et al. Diagnostic Criteria of Ulcerative Pyoderma Gangrenosum: A Delphi Consensus of International Experts. JAMA Dermatol. 2018 Apr 1;154(4):461-466. https://doi.org/10.1001/jamadermatol.2017.5980
- David H. Gutmann, MD, PhD; Arthur Aylsworth, MD; John C. Carey, MD; et al The Diagnostic Evaluation and Multidisciplinary Management of Neurofibromatosis 1 and Neurofibromatosis 2. JAMA. 1997;278 (1):51-7. https://doi.org/10.1001/jama.1997.03550010065042
- Ashchyan HJ, Butler DC, Nelson CA, Noe MH, Tsiaras WG, Lockwood SJ, et al. The Association of Age with Clinical Presentation and Comorbidities of Pyoderma Gangrenosum. JAMA Dermatol. 2018; 154(4):409. https://doi.org/10.1001/jamadermatol.2017.5978

- 5. Landry JP, Schertz KL, Chiang Y-J, Bhalla AD, Yi M, Keung EZ, et al. Comparison of Cancer Prevalence in Patients With Neurofibromatosis Type 1 at an Academic Cancer Centre vs in the General Population From 1985 to 2020. JAMA Netw Open. 2021;4(3):e210945.

 h t t p s : / / d o i . o r g / 1 0 . 1 0 0 1 / jamanetworkopen.2021.0945
- Palanivel JA, Macbeth AE, Levell NJ. Pyoderma Gangrenosum in association with Janus kinase
 (JAK2 V617F) mutation. Clin Exp Dermatol.
 2013; 38(1):44-6. https://doi.org/10.1111/j.1365-2230.2012.04375.x
- Sachs Z, Been RA, DeCoursin KJ, Nguyen HT, Mohd Hassan NA, Noble-Orcutt KE, et al. Stat5 is critical for the development and maintenance of myeloproliferative neoplasm initiated by NF1 deficiency. Haematologica. 2016;101(10):1190-9. https://doi.org/10.3324/haematol.2015.136002
- 8. Mishra D, Sharma S, Sharma A, Jain S, Dhir V. Alopecia as the first manifestation of azathioprine myelosuppression in a genetically predisposed patient. Indian J Rheumatol. 2019;14(1):61. https://doi.org/10.4103/injr.injr_127_18