# Adams - Oliver Syndrome

Joshi A1, Karnawat BS2, Jangid MK3

#### **Abstract**

Aplasia cutis congenita is characterized by congenital absence of portion of skin over a localized or widespread area. Adams-Oliver syndrome (subtype-II of ACC) is associated with distal limb reduction anomalies. We describe an infant with this uncommon disease associated with multiple midline lesions, which is a rare occurrence.

**Key words:** Adams-Oliver Syndrome, Aplasia cutis congenita, Hypoplastic toes

## Introduction

Aplasia cutis congenita (ACC) is characterized by congenital absence of a portion of skin over a localized or widespread area. Frieden classified ACC into 9 subtypes. (Table 1) Adams-Oliver syndrome (AOS) is subtype- II of ACC which is associated with distal limb reduction anomalies. Multiple systems may be involved including central nervous system, cardiovascular system, gastrointestinal and genitourinary systems. Internal anomalies may be severe and lethal. <sup>1,2</sup>We present a case of AOS with isolated terminal limb defects and aplasia cutis congenita involving the scalp and the back without any systemic involvement, which is a rare occurrence.

## The Case

A five month old male child presented with bald scars over the scalp and back since birth. He was born at term by normal vaginal delivery to primigravida mother with uneventful antenatal period. Parents were non-consanguineous. There was no history of maternal drug intake, infection or radiation exposure during pregnancy. There was no family history of AOS, mental retardation or central nervous system anomalies. Physical growth and psychomotor development were within normal limits. On examination he had a smooth, round bald scar of 9 cm maximum diameter with dilated veins and a rim of hypertrichosis surrounding it over mid scalp. Similarly a linear, stellate bald scar of 21 cm maximum diameter with glistening surface, surrounded by rim of hyper pigmented skin was present over lower mid-back (Fig.1). He had hypoplasia of toes in both feet, more marked in little toes (Fig.2). Radiograph of feet showed hypoplastic phalanges in all toes with absence of distal phalanges in little toes (Fig.3). Radiograph of spine and USG cranium were normal.

<sup>1</sup>Dr. Avadhesh Joshi, MBBS, MD, Senior Resident, Department of Paediatrics, JLN Medical College, Ajmer, Rajasthan, <sup>2</sup>Dr. Bhag Singh Karnawat, MBBS. MD, Senior Professor and Head, Department of Paediatrics, JLN Medical College, Ajmer, Rajasthan, <sup>3</sup>Dr. Manoj Kumar Jangid, MBBS, MD Pediatrics, Specialist Pediatrics, NMC Hospital, Dubai Investments Park, Dubai, United Arab Emirates.

#### Address for correspondence:

Dr. Avadhesh Joshi E-mail: joshi.kmc@gmail.com

#### How to cite

Joshi A, Karnawat BS, Jangid MK. Adams – Oliver Syndrome. J Nepal Paediatr Soc 2015;35(2):168-171.

doi: http://dx.doi.org/10.3126/jnps.v35i2.12409

This work is licensed under a Creative Commons Attribution 3.0 License.



Systemic examination including funduscopy was normal.

## Discussion

Aplasia cutis congenita (ACC) is a rare inherited developmental characterized by absence of skin in small patches. The etiology is not certain but suggested causes include ectodermal arrest during embryogenesis, compromised vasculature to the skin during embryogenesis, trauma, teratogens (methimazole), amniotic bands genetic factors. Pulmonary hypertension, periventricular leukomalacia and retinal folds were also proposed as causative mechanisms. More recently abnormal pericyte recruitment to blood vessels was postulated as a possible etiology<sup>3,4,5</sup>.

168-

Table 1: Classification and Salient features of Aplasia Cutis Co	Congenita
--	-----------

Туре	Sites	Transmission	Associated Malformations
Туре І	Scalp (usually vertex)	Autosomal dominant	Nil
Type II (Adams	Scalp (usually midline)	Autosomal dominant/	Limb reduction anomalies
Oliver syndrome		sporadic	
Type III	Scalp (asymmetrical)	Sporadic	Epidermal naevi
Type IV	Any		Omphalocele, gastroschisis,
		Sporadic/multifactorial	encephalocele,spinal dysraphism,
			prosencephaly
Type V	Limbs/ trunk	Unknown	Twins with one sibling usually fetus
			papyraceous
			Pyloric /duodenal atresia, narrow palpebral
Type VI	Extremities	Autosomal recessive or	fissures, nasal hypoplasia, low set ears,
		dominant	micrognathia, syndactyly, hypoplastic nails,
			overlapping of fingers, Simian crease
Type VII	Scalp/limb/trunk	Sporadic	Methimazole induced
Type VIII	Linear unilateral	Sporadic	Varicella/Herpes infection
Type IX	Scalp	Sporadic/ Autosomal	Trisomy 13, 4 p-syndrome, Johanson-
			Blizzard Syndrome, Delleman-Orthuys
			Syndrome.

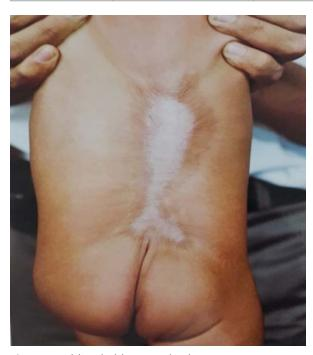

Fig 1: A mid-line bald scar on back

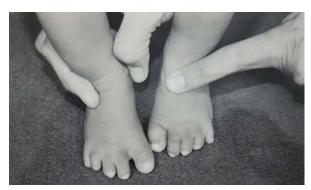

Fig 2: Showing hypoplasia of toes in both feet

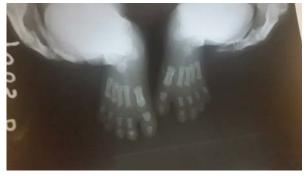

**Fig 3:** X-ray feet showing hypoplastic phalanges and absent distal phalanges in little toes

Adams Oliver syndrome (ACC type II) is characterized by distal limb reduction anomalies in association with the absence of skin. It is most commonly transmitted as an autosomal dominant trait with variable penetrance and expression, but autosomal recessive (AR) mode of inheritance and sporadic cases are also reported<sup>4</sup>. There are no differences in clinical manifestations based on the mode of inheritance. In our case, there was no family history of AOS, so it is most likely a sporadic one.

The skin lesions are characteristically solitary or multiple bald scars over the parietal area of skull, near the site of posterior fontanelle accompanied by dilated scalp veins. At birth the lesions may have already healed with scarring as an atrophic, parchment like scar with associated alopecia or may remain superficially eroded to deeply ulcerated.

 The commonest limb anomaly is in the form of hypoplastic or absent distal phalanges. Other anomalies include syndactyly, brachydactyly, polydactyly and oligodactyly but some cases may have amelia of upper and lower limbs<sup>2,6</sup>. AOS usually affects lower limbs more severely than the upper limbs.

Various intracranial anomalies described in these patients include encephalocele, microcephaly, cortical dysplasia, pachygyria, hypoplastic corpus callosum, parenchymal calcifications, abnormal cerebral vasculature and ventriculomegaly. Due to these abnormalities, symptoms like spastic hemiplegia, epilepsy and mental retardation are frequently found in AOS patients<sup>7</sup>.

Cardiovascular malformations include obstructive defects in left heart, valvular anomalies, pulmonary vascular malformation and pulmonary hypertension<sup>5</sup>.

Other associated anomalies reported are cutis marmorata telangiectasia congenita, gastrointestinal and hepatic malformations, genitourinary malformations, skin tags, super-numerary nipples, microphthalmia, hereditary hemorrhagic telangiectasia, cleft lip and wooly hair<sup>8, 9</sup>.

Apart from classical scalp lesion and limb anomalies, the present case had a stellate large bald scar over back which is an unusual occurrence. In fact, about 80% of all skin lesions reported are on the scalp. Lesions are single in about 70% of cases, double in about 20% and triple in about 5 % <sup>1</sup>. Major complications are rare but include secondary local infection, hemorrhage, meningitis or sagittal sinus thrombosis. Our patient received symptomatic treatment and the hospital stay was uneventful.

The differential diagnoses include obstetric trauma, focal dermal hypoplasia, trisomy 13 and amniotic band sequence<sup>2</sup>. latrogenic scalp defects following the use of forceps or scalp electrodes during labour can be mistaken for congenital absence of skin, a confusion which may have significant medico-legal repercussions. History of use of such instruments during delivery and absence of any other associated congenital anomaly may help to distinguish between the two. Focal dermal hypoplasia is characterized by linear streaks of atrophied skin, telangiectasia with soft, fatty nodules and digital malformations. Trisomy 13 is distinguished by associated characteristic findings including holoprosencephaly, micropthalmia, iris colobomas, cleft lip and/or palate and port wine stain on the forehead and rare survival beyond infancy. In amniotic band sequence, lesions may occur at any site

and are unlikely to be symmetrical.

Prognosis of the isolated or smaller skin lesion(s) is good if care is taken to prevent secondary infection and trauma using gentle cleaning, bland ointment and appropriate antibiotics if infection occurs<sup>2</sup>. They tend to heal spontaneously from the margins in due course of time leaving behind a smooth, yellowish, hairless and papery scar. Larger defects may need grafting or flap rotation<sup>10</sup>.

Genetic counseling is difficult because of possible heterogeneity and broad spectrum of symptoms but should be considered if associated anomalies and family history are noted<sup>4</sup>. Prenatal diagnosis, as well as the assessment of severity is possible even in the first trimester<sup>11</sup>.

### Conclusion

Aplasia cutis congenita, so extensive, is rare. It is part of many syndromes and hence may be associated with multiple other major congenital anomalies. Hence, any baby with aplasia cutis should be evaluated for intracranial, cardiovascular, gastrointestinal, hepatic, genitourinary and limb anomalies. Moreover, as it may sometimes be misdiagnosed as an avulsion caused by vacuum application during delivery, correct diagnosis of aplasia cutis is of medico-legal significance. Hence this case is reported to highlight the importance of aplasia cutis congenita.

## References

- 1. Frieden IJ. Aplasia cutis congenita: A clinical review and proposal for classification. *J Am Acad Dermatol* 1986;14:646-660.
- 2. Adams FH, Oliver CP. Hereditary deformities in man: due to arrested development. *J Hered* 1945;36:3–7.
- 3. Guillen PS, Pichardo AR, Martinex FC. Aplasia cutis congenital. *J Am Acad Dermatol* 1985;2:203-206
- Bakry O, Attia A, El Shafey EN. Adams-Oliver Syndrome. A case with isolated aplasia cutis congenita and skeletal defects. J Dermatol Case Reports 2012;6(1):25-28.
- Swartz EN, Sanatani S, SandorGG, Schreiber RA. Vascular abnormalities in Adams-Oliver syndrome: cause or effect? Am J Med Gen 1999;82:49–52.
- Sankhyan N, KaushalRK, Jaswal RS. Adams-Oliver syndrome: a case with complete expression. J Dermatol 2006;33:435–436.

J. Nepal Paediatr. Soc.

- 7. McGoey RR, Lacassie Y. Adams-Oliver syndrome in siblings with central nervous system findings, epilepsy, and developmental delay: refining the features of a severe autosomal recessive variant. *Am J Med Genet 2008*;146:488–491.
- 8. SeoJK, Kang JH, Lee HJ, Lee D, Sung HS, Hwang SW. A case of Adams-Oliver syndrome. *Ann Dermatol* 2010;22:96–98.
- 9. Barton BK, Hauser L, Nadler HL. Congenital scalp defects with distal limb anomalies: Report of a family. *J Med Genet 1976*;13:466-8
- Silva Joacil C. da, Almeida João Paulo C. de, Serra Suzana, Faquini Igor, Quinino Saul, Magalhães Francisco Nêuton de O. et al. Aplasia cutis congenita of the scalp. Arq Neuro-Psiquiatr 2008;66(3b):752-54.
- Becker R, Kunze J, Horn D, Gasiorek-Wiens A, Entezami M, Rossi R, Guschmann M, Sarioglu N. Autosomal recessive type of Adams-Oliver syndrome: prenatal diagnosis. *Ultrasound Obstet Gynecol* 2002;20:506–510.