# Solid pseudopapillary neoplasm of the pancreas

#### Ghimire R<sup>1</sup>, Bohara TP<sup>2</sup>, Rupakheti S<sup>3</sup>, Joshi MR<sup>4</sup>, Sharma SK<sup>5</sup>

<sup>1</sup>Roshan Ghimire, Lecturer; <sup>2</sup>Tanka Prasad Bohara, Lecturer; <sup>3</sup>Shail Rupakheti, Lecturer; <sup>4</sup>Mukunda Raj Joshi, Associate Professor; <sup>5</sup>Sunil Kumar Sharma, Professor; Department of General Surgery, Kathmandu Medical College Teaching Hospital, Kathmandu, Nepal

#### Abstract

Solid Pseudopapillary Neoplasm (SPN) of pancreas is atypical and uncommon pancreatic neoplasm which accounts for less than one percent of all pancreatic tumours. It is more common in females but has also been described in males. It has distinct radiological and histological features. Surgical resection is the mainstay of treatment.

We report two cases of pancreatic neoplasm which were revealed as pseudopapillary tumour on histopathology report and both of the patients are doing well in follow up.

Key words: Pancreatic Neoplasm, Pseudopapillary Tumour

#### **INTRODUCTION**

**S**olid Pseudopapillary Neoplasm (SPN), first described by Frantz in 1959<sup>1</sup>, is a rare pancreatic neoplasm accounting for only one percent of pancreatic neoplasm<sup>2</sup>. The rarity of SPN further contributes to lack of consensus in both diagnosis and treatment<sup>2, 3</sup>. SPN typically occur in young women of age 20 to 30 years and are almost always benign in character. However, up to 20% may demonstrate a malignant character<sup>2, 4, 5</sup>. Nearly 100% five year survival is achieved on patients with benign SPN, who lack lymph node invasion or distant metastasis. However, overall five year survival is estimated to be 95% including patients with malignant disease<sup>2, 4, 6</sup>. The few patients that do not survive succumb to metastatic disease<sup>2</sup>.

Here we present two cases of SPN, one in female and other in male and tumour located in head and tail of pancreas respectively.

#### Address for correspondence

Dr. Roshan Ghimire Lecturer Department of General Surgery Kathmandu Medical College Teaching Hospital, Kathmandu, Nepal Email: roshanghimire@mail.com

## **CASE REPORT**

#### Case 1

A 44 years old female presented at Kathmandu Medical College Teaching hospital (KMCTH), Sinamangal with complains of intermittent upper abdominal pain for one month which was insidious in onset, dull aching and non-radiating, associated with intermittent non-projectile. bilious vomiting. Her pulse rate was 70/min and her blood pressure was 120/80 mmHg. There was no pallor and jaundice. The abdomen was soft but a firm; non tender immobile mass of 10 cm diameter was palpable in epigastrium. Laboratory data including haematology, blood chemistry, including amylase and lipase were within normal limits. Ultrasound abdomen showed a pancreatic tumour with solid and cystic components. Computed Tomography (CT) scan demonstrated a large predominantly cystic mass having irregular wall and containing nodular excrescence, with variable thickness septa arising from head of the pancreas causing splaying of pancreatic head parenchyma and extending anteriorly as an exophytic mass (Figure 1). Superior mesenteric vein (SMV) and SMV/splenic vein confluence were broadly abutted by the mass with flattening, probably due to infiltration.

#### Solid Pseudopapillary Neoplasm of the Pancreas

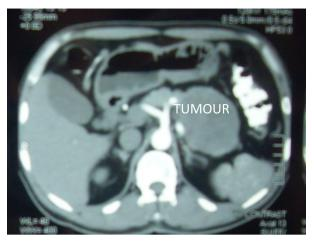

Figure 1: CT scan image of abdomen showing pancreatic head mass

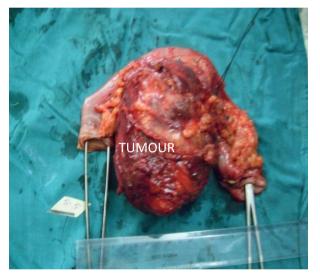

Figure 2: Specimen after pancreaticoduodenectomy

Pancreaticoduodenectomy was done on 2009 August 23. The resected tumour was 12 cm  $\times$  10 cm in size, firm in consistency, surrounded by pseudocapsule (Figure 2). Cut section showed cystic areas, with gelatinous substance, necrosis and haemorrhagic area. Histopathological examination was suggestive of solid pseudopapillary tumour of pancreas. Post operative period was uneventful and she was discharged on eighth post operative day. She is doing well in follow up of two years.

# Case 2

A 43 years old gentleman presented to KMCTH, Sinamangal with complains of intermittent upper abdominal pain for two month which was insidious in onset, dull aching. His pulse rate was 80/min and blood pressure was 110/70 mmHg. There was no pallor and jaundice. The abdomen was soft, no mass was palpable. Laboratory data including haematology, blood chemistry, including amylase and lipase were within normal limits. He had history of hospital admission for diabetic ketoacidosis two months back.

Ultrasound abdomen and CT scan revealed a mixed echogenic mass at the tail of pancreas of around 10 cm  $\times$  8 cm suggestive of a neuroendocrine tumour (Figure 3).

Distal Pancreatectomy with splenectomy was done on 2010 August 19. The resected tumour was 10 cm × 8 cm in size, soft in consistency, surrounded by pseudocapsule (Figure 4). Cut section showed cystic areas, with gelatinous substance, necrosis and haemorrhagic area. Histopathological examination was suggestive of solid pseudopapillary tumour of borderline malignancy of

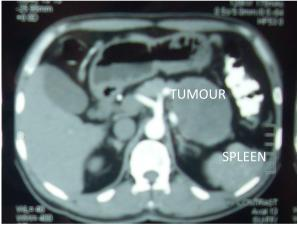

Figure 3: CT scan image of abdomen showing pancreatic tail mass (Case 2).

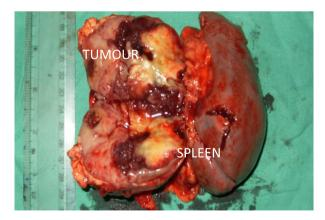

Figure 4: Specimen after Distal Pancreatectomy with splenectomy (Case 2).

pancreas. Post operative period was uneventful and he was discharged on 10<sup>th</sup> postoperative day. He is doing well in follow up of 18 months.

## DISCUSSION

Solid Pesudopapillary Neoplasm is uncommon pancreatic neoplasm accounting for about one percent of pancreatic neoplasm<sup>2, 7</sup>. SPN predominantly involve young female of age 20 to 30 years suggesting that hormonal factors contribute to the tumour growth<sup>8-10</sup> but has also been described in males and children <sup>2, 4, 11</sup>.

SPN may present as non specific abdominal complains, abdominal mass or fullness and incidental radiological findings<sup>12</sup>. While asymptomatic presentation was prevalent in past, with wide spread use of ultrasonogram and other imaging modalities, incidental finding is becoming more common now <sup>13-15</sup>. Pain and abdominal mass or fullness is reported as most common symptoms<sup>13</sup>. A study reported abdominal pain as frequent as 67%, back pain 10%, weight loss 10%, nausea and vomiting 10% and diarrhoea five percent<sup>16</sup>. Less frequent symptoms include jaundice, gastrointestinal obstruction, anaemia and pancreatitis<sup>17</sup>.

A cross-sectional abdominal imaging is most important investigation which shows distinct characteristic large encapsulated mass with solid and cystic components, and intra-tumoural haemorrhage<sup>15, 18</sup>. However laboratory studies including tumour markers are unhelpful<sup>15</sup>.

The pathological characteristic of SPN is also distinct which include larger size on presentation. However, despite large size, resection margins are negative with minimal rate of lymph node involvement and low malignant potential <sup>2, 4, 19.</sup>. Gross examination reveals a typical gelatinous structure mixed with solid component with variable amounts of necrosis, haemorrhage, and cystic changes7. However SPN in men tend to be solid<sup>11</sup>. Microscopically, cystic parts are surrounded by solid tumor tissue with characteristic pseudopapillary structures which penetrate as finger like projection into these cystic areas with areas of haemorrhage and necrosis 9, 20. All these SPN demonstrate nuclear accumulation of Beta-catenin and cytoplasmic

protein in immunohistochemistry and 86% of them had activating mutation of beta–catenin gene<sup>11</sup>. No pancreatic neuroendocrine tumours showed such immunohistochemical findings and genetic alteration. Hence, nuclear accumulation of beta-catenin appears to be useful markers of SPN<sup>11</sup>.

The mainstay of treatment of SPN is surgical resection. Extent and type of surgery depends on the location of the tumour. Tumour located in head of pancreas needs pancreaticoduodenectomy, that in neck needs central resection and tumour in body and tail are dealt with distal resection<sup>12,21</sup>. Aggressive surgical approach towards local and distal metastasis is justified due to excellent long term prognosis even in presence of metastatic disease<sup>12</sup>. Several studies have reported successful enblock resection of locally advanced SPN involving the portal vein, SMV and artery, spleen or duodenum<sup>2,13,14</sup>. Even synchronous resection of liver metastasis is suggested because greater than five year survival has been reported after their removal<sup>2,3,22,23</sup>. Metastatic disease may occur in up to 20% of patients which are mostly confined to liver, mesentry and peritoneum<sup>2, 3, 22</sup>.

Pancreatic fistula is the most common post-operative complication. Other reported complications include pancreatic abscess, intestinal obstruction, cholangitis, pneumonitis and wound infection<sup>13, 14, 23</sup>.

The role of laparoscopic surgery has developed over years to include pancreatic surgery. However, its role for malignancy is reported to be less than 10% and long term results are still awaited<sup>24</sup>. Laparoscopic surgery may be a reasonable option for SPN of pancreas due to their low malignant potential and younger population of patient<sup>16, 24</sup>.

## CONCLUSION

SPN of pancreas are rare and one of few malignant pancreatic tumors that can be treated effectively if diagnosed correctly. SPN is more common in females of reproductive age and present as abdominal mass or pain. It has distinct feature in imaging and histopathology. Surgical resection is the main stay of therapy. Laparoscopic surgery may be a reasonable option.

# REFERENCES

- Crucitti A, Grossi U, Giustacchini P. Solid pseudopapillary tumor of the pancreas in children: report of a case and review of the literature. Updates Surg. 2010;62(1):69-72.
- Papavramidis T, Papavramidis. Solid Pseudopapillay tumors of the pancreas: review of 718 patients reported in English Literature. J Am Coll Surg. 2005;200:965-72.
- Martin RC, Klimstra DS, Brennan MF, Conlon KC. Solid pseudopapillary tumor of the pancreas: a surgical enigma? Ann Surg Oncol. 2002;9:35-40.
- Goh BK, Tan Y, Cheow PC, Chung AY, Chow PK, Wong WK, et al. Solid pseudopapillary neoplasm of the pancreas: An updated experience. J Surg Oncol. 2007; 95(8):640-4.
- Hamoudi AB, Misugi K, Grosfeld JL, Reiner CB. Papillary epithelial neoplasm of pancreas in a child. Report of a case with electron microscopy. Cancer. 1970; 26:1126-34.
- Zinner MJ, Shurbaji MS, Cameron JL. Solid and papillary epithelial neoplasm of the pancreas. Surgery. 1990;108:475-80.
- Klimstra DS, Wenig BM, Heffess CS. Solidpseudopapillary tumor of the pancreas: A typically cystic carcinoma of low malignant potential. Semin Diagn Pathol. 2000; 17:66-80.
- Zamboni G, Bonetti F, Scarpa A, Pelosi G, Doglioni C, Iannucci A,et al.Expression of progesterone receptors in solid- cystic tumor of pancreas: A clinicopathological and immunohistochemical study of ten cases. Virchows Archiv- A Pathol Anat Histopathol. 1993; 423:425-31.
- Nishihara K, Tsuneyoshi M, Ohshima A, Yamaguchi K. Papillary cystic tumor of pancreas. Is it a hormone- dependent neoplasm? Pathol Res Pract. 1993; 189:521-6.
- Takahashi Y, Nobuyoshi, Onozato K, Shibata T, Kosuge T, Nimura Y, et al. Solid- pseudopapillary neoplasm of pancreas in men and women: Do they differ? Virchows Arch. 2006; 448:561-9.
- Grosfeld JL, Clatworthy HWJr,Hamoudi AB. Pancreatic malignancy in chidren. Arch Surg. 1970; 101:370-5.
- De Castro SMM, Singhal D, Aronson DC, Busch OR, van Gulik TM, Obertop H, et al. Management of solid pseudopapillary neoplasm of the pancreas: A comparison with standard pancreatic neoplasm. World J Surg. 2007; 31:1129-34.
- 13. Tipton SG, Symrk TC, Sarr MG, Thompson GB.

Malignant potential of solid pseudopapillary neoplasm of the pancreas. Br J Surg. 2006; 93:733-7.

- Machado MC, Machado MA, Bacchella T, Jukemura J, Almeida JL, Cunha JE. Solid pseudopapillary neoplasm of the pancreas: distinct pattern of onset, diagnosis and prognosis for male vsfemale patients. Surgery. 2008; 143:29-34.
- Mortenson MM, Katz MH, Tamm EP, Bhutani MS, Wang H, Evans DB, et al. Current diagnosis and management of unusual pancreatic tumor. Am J Surg. 2008; 196:100-13.
- Matos J M, Grutzmann R, Agaran N P, Saeger HD, Kumar HR, Lillemoe KD, et al. Solid pseudopapillary neoplasm of the pancreas: a multi institutional study of 21 patients. J Surg Research. 2009; 157:e137–42.
- 17. Madan AK, Weldon CB, long WP, Johnson D, Raafat A. Solid and papillary epithelial neoplasm of the pancreas. J Surg Oncol. 2004; 85:193-8.
- Buetow PC, Buck JL, Pantongrag-Brown L, Beck KG, Ros PR, Adair CF. Solid and papillary epithelial neoplasm of the pancreas:Imagingpathologic correlation on 56 cases. Radiology. 1996; 199:707-11.
- Adams AL, Siegal GP, Jhala NC. Solid pseudopapillary tumor of the pancreas: A review of salient clinical and pathological features. Adv Anat Pathol. 2008; 15:39-45.
- 20. Klimstra DS, Pitman MB, Hruban RH. An algorithmic approach to the diagnosis of pancreatic neoplasms. Arch Pathol Lab Med. 2009; 133(3):454-64.
- Romics L, Olah A, Belagyi T, Hajdú N, Gyurus P, Ruszinkó V. Solid pseudopapillary neoplasm of the pancreas- proposed algoriths for diagnosis and surgical treatment. Langenbecks Arch Surg. 2010; 395(6):747-55.
- 22. Klimstra DS, Wenig BM, Heffess CS. Solid pseudopapillary tumor of pancreas: a typically cystic carcinoma of low malignant potential. Semin Diagn Pathol. 2000; 17:66-80.
- Panieri E, Krige JE, Bornman PC, Graham Sm, Terblanche J, Cruse JP.Operative management of papillary cystic neoplasms of the pancreas. J Am Coll Surg. 1999;186:319-24.
- Mabrut JY, Fernandez-Cruz L, Azagra JS, Bassi C, Delvaux G, Weerts J, et al. Laparoscopic pancreatic resection: Results of multicenter European study of 127 patients. Surgery. 2005; 137(6):597-605.