ORIGINAL ARTICLE

ASIAN JOURNAL OF MEDICAL SCIENCES

The adequacy of tissue obtained by percutaneous needle autopsy in comparison to conventional autopsy for lung and liver tissues

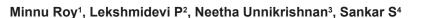

¹Junior Resident, ²Associate Professor (CAP), ³Assistant Professor, ⁴Professor, Department of Pathology, Government Medical College, Kottayam, Kerala, India

Submission: 18-05-2024

Revision: 02-10-2024

Publication: 01-11-2024

Access this article online

http://nepjol.info/index.php/AJMS

DOI: 10.3126/ajms.v15i11.60340

Copyright (c) 2024 Asian Journal of

Website:

ABSTRACT

Background: Autopsies are done since the olden days to study anatomy, to learn pathology, and to identify the cause of death. However, this procedure is not widely accepted due to lack of facilities, reluctancies by relatives, various religious and ethical issues, and fear of transmission of communicable diseases. Percutaneous needle autopsies have bridged these shortcomings and provide better results when done under radiological guidance. Aims and Objectives: The aim of the study was to determine the adequacy of tissue obtained by percutaneous needle autopsy in comparison to conventional autopsy for lung and liver tissues. Materials and Methods: Descriptive study, done in autopsies performed in the Department of Forensic Medicine and Department of Pathology, Government Medical College Kottayam. Percutaneous needle samples are obtained from lungs and liver using surface landmarks. Samples are also obtained after opening the deceased body. After microscopic examination, adequacy is observed and morphological findings are compared. Results: In lungs, 164 samples met the adequacy criteria and 156 samples showed similar morphological findings by both methods; in the liver 159 samples met the adequacy criteria and 151 samples showed similar morphological findings by both methods. In lungs and liver, the most common histological finding was congestion. Conclusion: Percutaneous needle autopsies and the tissue thus obtained are adequate and comparable when compared to conventional autopsies. The findings are more comparable in diffuse lesions rather than in localized lesions.

Key words: Adequacy; Conventional autopsy; Necropsy; Percutaneous needle autopsy; Histomorphology

INTRODUCTION

Autopsies are of great value due to its importance in helping out to reach the cause of death in many suspicious and natural deaths.^{1,2} Conventional autopsies are the mainstay and gold standard in this procedure, but they are not widely accepted due to many reasons.

Percutaneous needle autopsies help to overcome many of the hurdles which limit the use of conventional autopsies which made needle autopsies to be accepted in practice aided by radiological modalities which can improve the sample collection. In our study, we chose lung and liver tissues for comparison primarily because of the ease in accessibility of these organs from outside the body.

Aims and objectives

To determine the adequacy of needle autopsy in comparison to conventional autopsy for lung and liver tissues.

MATERIALS AND METHODS

A descriptive study was done on 188 autopsies. All autopsies done during the study period of 18 months in the adult population (above 18 years) were included except those

Address for Correspondence:

Dr. Minnu Roy, Junior Resident, Department of Pathology, Government Medical College, Kottayam, Kerala, India. Mobile: 9789248712. **E-mail:** minnuroy1994@gmail.com





E-ISSN: 2091-0576

P-ISSN: 2467-9100

This work is licensed under a Creative Commons Attribution-NonCommercial 4.0 International License.

cases where there were delays in post-mortem procedure, cases with burns, and decomposed bodies.

Using 11-size blade, a small nick is made over the sites proposed to take the biopsies. Using 16 G trucut biopsy needle, percutaneous samples are taken from lungs and liver using surface landmarks (liver - along the midclavicular line under the rib arch transabdominally, lung - both lungs at the level of 3rd intercostal space or from 6th to 7th intercostal space along the midaxillary line).³ Multiple passes (a minimum of 10 passes) are made. The sample is also taken when the deceased is opened for conventional autopsy (from suspicious areas also if any present). Samples obtained through both methods are fixed in 10% formalin, processed, stained using eosin and hematoxylin, and examined and compared histopathologically. The adequacy is assessed by observing the following criteria:

Liver – Number of portal tracts (at least with 10 portal tracts and 1cm in length).⁴ Cases which are inadequate but with significant pathological findings will be considered adequate.

Lungs – To obtain adequate samples, multiple passes are made covering a wider area of lung tissue. Since there are no definite adequacy criteria for trucut biopsies in lungs, in our study, at least 10 passes will be made from each lung to obtain enough samples for histopathological examination and comparison. A minimum number of 75 alveoli in each core is considered as adequate in our study (a pilot study was done to obtain the adequate number of alveoli). Samples which have significant pathological findings will also be considered as adequate samples.

Inclusion criteria

Adults in whom autopsies are done during the study period.

Exclusion criteria

Cases where delayed post-mortem is done, burns, decomposed bodies.

The tissues obtained are observed and compared to study the proportion of the samples with similar morphological findings by both methods and adequacy is also observed. The data obtained are entered using Microsoft Excel, analyzed using SPSS software.

RESULTS

In our study, samples from both lungs and liver were obtained from all 188 cases. In this study, the maximum number of cases were from the age group 50 to 59 (26.6%) followed by 60–69 (22.3%) with 156 males (82.98%) and 32 females (17.02%). Considering the adequacy

of trucut samples, 164 samples (87%) from lungs and 159 samples (85%) from the liver were adequate. On comparing the histomorphological findings, 156 samples (83%) from lungs and 151 samples (80%) from the liver showed similar and comparable morphological findings. Histomorphological categories were categorized as normal, non-significant pathology, significant pathology, and lethal pathology. In our study, 153, 33, and two cases were categorized as non-significant, significant, and lethal pathology, respectively, in lungs and 4, 118, and 66 cases were categorized as normal, non-significant, and significant pathology, respectively, in liver. The most common histomorphological finding in lungs and liver is congestion (Tables 1 and 2). The findings which were missed in trucut biopsies are pneumonia and emphysema in lungs and early cirrhotic changes in the liver (Table 3). In our study, most of the deaths were due to road traffic accidents (34.6%) followed by hanging (23.9%).

DISCUSSION

Needle autopsy has many advantages when considering routine autopsy like the procedure can be done by a trained personnel, samples can be collected from almost all organs using surface landmarks, the risk of disease transmission is less, autolytic features are minimal, the procedure is less expensive, can be done immediately after death, samples can be submitted for frozen sections⁵ and electron microscopy,^{6 min}imal or no disfigurement of the deceased. Documentations about needle autopsies are noted since 1955 (by Terry).⁷ In the earlier days, necropsies/needle autopsies were done to detect HIV, cerebral malaria, and circumstances where the consent for a complete autopsy was not obtained.⁸⁻¹⁰

Even though the procedure is less cumbersome and feasible, its use is not widely accepted due to the inability to view the internal organs *in situ*, to obtain samples from small organs such as parathyroid, adrenals, and thymus, to obtain representative samples in cases with localized lesions in the organs.¹¹

Guided needle autopsies have bridged the gap which was seen in blind biopsies and are being used as a part of virtual autopsy and minimally invasive autopsy.^{12,13} Virtual autopsy can detect post-mortem changes and identify the cause of death and is also feasible to collect samples from suspicious/localized lesions.^{12,14-16}

Guided autopsies can be done with the aid of ultrasonogram or computed tomography or magnetic resonance imaging^{14,15,17-21} which can improve the success rates of obtaining representative samples.

Roy, et al.: Percutaneous needle autopsy versus conventional autopsy

Table 1: Histomorphological findings in lungs age groupwise							
Age group	Cong	Edema	Hmg	Pigment	C/c infl	Emphy	Pneu
20–29	15	10	3	8	1	1	2
30–39	13	10	0	5	0	2	4
40–49	24	18	0	6	1	1	4
50–59	37	27	4	12	1	3	7
60–69	27	28	4	12	3	2	5
70–79	13	12	0	6	0	0	2
80–89	8	5	1	5	1	3	0

Cong: Congestion, Hmg: Hemorrhage, Pigment: Pigment-laden macrophages, C/c infl: Chronic inflammation, Emphy: emphysema, PNEU: Pneumonia

Table 2: Histomorphological findings in liver age groupwise								
Age group	Normal	Cong	Chole	Fatty change	Sig Stea	Sh	Ec	Cir
20–29	1	5	1	5	1	3	4	3
30–39	0	5	1	5	3	4	6	1
40–49	1	11	1	8	4	5	6	3
50–59	0	15	3	18	4	7	7	5
60–69	0	15	1	14	4	5	8	2
70–79	0	5	8	2	2	3	1	0
80–89	0	8	1	2	0	1	2	0

Cong: Congestion, Chole: Cholestasis, Sig Stea: Significant steatosis, Sh: Steatohepatitis, Ec: Early cirrhosis, Cir: Cirrhosis

Table 3: Significant pathologies missed in trucutbiopsies				
Lung		Liver		
Pneumonia	Emphysema	Early cirrhosis		
11 (6%)	5 (3%)	8 (4%)		

The needle used for this purpose has undergone several modifications starting from Iversen Roholm needle and Vim Silverman needle to semiautomatic needles to automatic biopsy guns.⁷

One hundred and fifty-six samples (83%) from lungs showed similar morphological findings in both trucut biopsy and conventional autopsies (Figure 1). In Foroudi et al.'s study, 38% of samples from lungs showed similar findings.¹¹ 151 samples (80%) from the liver showed similar morphological findings in both trucut and conventional autopsies (Figure 1). In Foroudi et al.'s study, 48% of samples from the liver showed similar findings.¹¹ In Huston et al.'s study needle sampling correlated with the complete autopsy in 87% of cases.¹⁶ In West and Chomet's study, 48% of samples showed similarity (included samples from lung, liver, and kidney).²²

In our study, more than one histological finding was observed in the majority of the cases for both lungs and liver. Non-neoplastic findings were obtained in our study.

In lungs, the most common finding was congestion (137 cases, 72.87%) followed by edema (110 cases, 58.5%). Khare et al.'s study showed congestion and edema to be the most common finding in lungs.²³ In Jagadish et al.'s

study the majority of cases had congestion in 77.7% of cases and edemain 47.7% of cases.²⁴ In Pathak and Mangal study, 57.7% of cases showed congestion, 37.7% of cases showed edema and 24.4% showed pneumonia.²⁵ Terminal changes were seen which included pulmonary edema, emphysematous changes, congested blood vessels, and the presence of hemorrhage.²⁶ The most common artefacts encountered were bubble artifacts, hemorrhage, and artefactual collapse in trucut samples.

In liver, the most common finding was congestion, (34%) followed by fatty change (31.9%). Other findings are cholestasis (8%), significant steatosis (9.5%), steatohepatitis (11.1%), early cirrhosis (18.08%). These findings were seen in combinations with each other and also with other findings and are comparable with other studies. In Bhagat et al.'s study, the most common finding was steatosis 32.5%.²⁷ According to Patel et al., study, venous congestion of liver is terminal end stage of the death seen in most of the liver autopsies.²⁸ In Singh et al.'s study, most of the cases on histopathological examination showed sinusoidal and vascular congestion (20 cases, 43.5%).²⁹ In Alagarsamy et al.'s study, the majority of the cases had congestion 26%, followed by normal liver 22%, fatty changes 20%, cirrhosis 16%, and hepatitis 10%.³⁰

Autolysis was observed in 2 (1%) cases in lungs and 14 (7%) cases in liver from trucut samples. Autolytic changes are minimal in trucut samples due to the small size and better fixation of the samples.

Number of bronchioles could not be considered in adequacy criteria since they were not seen in most of

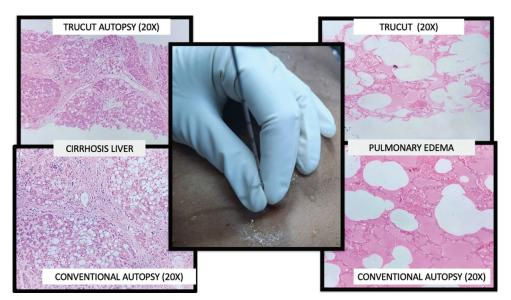

Figure 1: Trucut biopsy procedure and comparison between both the procedures in cases with cirrhosis and pulmonary edema with emphysematous changes

the biopsy samples. In our study, only 48 cases showed bronchioles in the trucut samples.

We concluded that percutaneous needle autopsies and the tissue obtained are adequate and comparable when compared to conventional autopsies; the findings are more comparable in diffuse lesions rather than in localized lesions and findings from lungs are more comparable than from liver in needle autopsies.

Limitations of the study

All the studied cases had only diffuse lesions predominantly and the lesions were non neoplastic. All the needle biopsies were done blindly without any radiological guidance. Hence localised lesions couldn't be sampled adequately.

CONCLUSION

We concluded that percutaneous needle autopsies and the tissue obtained are adequate and comparable when compared to conventional autopsies; the findings are more comparable in diffuse lesions rather than in localized lesions and findings from lungs are more comparable than from liver in needle autopsies.

ACKNOWLEDGMENT

Faculties and Laboratory staff, Department of Pathology and Department of Forensic Medicine, Government Medical College Kottayam, and Family members for their continuous support.

Presented as free paper in 90th IAPM Kerala Chapter Meet at Believers Church College, Thiruvalla, Kerala.

Asian Journal of Medical Sciences | Nov 2024 | Vol 15 | Issue 11

REFERENCES

- Saphir O, editor. Historical introduction. In: Autopsy Diagnosis and Technic. 4th ed. New York: Hoeber-Harper; 1958. p. 1-13.
- Ludwig J, editor. Principles of Autopsy Techniques, Immediate and Restricted Autopsies and Other Special Procedures. In: Handbook of Autopsy Practice. 3rd ed. Totowa, NJ: Humana Press; 2002. p. 3-6.
- Cox JA, Lukande RL, Kalungi S, Van de Vijver K, Van Marck E, Nelson AM, et al. Practice of percutaneous needle autopsy; A descriptive study reporting experiences from Uganda. BMC Clin Pathol. 2014;14:44.

https://doi.org/10.1186/1472-6890-14-44

- Torbenson MS, editor. General approach to biopsy assessment. In: Biopsy Interpretation of the Liver. Philadelphia, PA: Wolters Kluwer Health; 2014. p. 1-7.
- 5. McCarthy EF, Gebhardt F and Bhagavan BS. The frozen-section autopsy. Arch Pathol Lab Med. 1981;105(9):494-496.
- Trump BF, Valigorsky JM, Jones RT, Mergner WJ, Garcia JH and Cowley RA. The application of electron microscopy and cellular biochemistry to the autopsy. Observations on cellular changes in human shock. Hum Pathol. 1975;6(4):499-516. https://doi.org/10.1016/s0046-8177(75)80068-2
- Terry R. Needle necropsy. J Clin Pathol. 1955;8(1):38-41. https://doi.org/10.1136/jcp.8.1.38
- 8. Burton JL. Health and safety at necropsy. J Clin Pathol. 2003;56(4):254-260.
 - https://doi.org/10.1136/jcp.56.4.254
- Lucas SB. HIV and the necropsy. J Clin Pathol. 1993;46(12): 1071-1075.

https://doi.org/10.1136/jcp.46.12.1071

 Marsden PD. Needle autopsy. Rev Soc Bras Med Trop. 1997;30(2):161-162.

https://doi.org/10.1590/s0037-86821997000200012

 Foroudi F, Cheung K and Duflou J. A comparison of the needle biopsy post mortem with the conventional autopsy. Pathology. 1995;27(1):79-82.

https://doi.org/10.1080/00313029500169532

12. Das A and Chowdhury R. Searching cause of death through

different autopsy methods: A new initiative. J Family Med Prim Care. 2017;6(2):191-195.

https://doi.org/10.4103/jfmpc.jfmpc_194_16

- Filograna L, Pugliese L, Muto M, Tatulli D, Guglielmi G, Thali MJ, et al. A practical guide to virtual autopsy: Why, when and how. Semin Ultrasound CT MR. 2019;40(1):56-66. https://doi.org/10.1053/j.sult.2018.10.011
- Latten BG, Bakers FC, Hofman PA, Zur Hausen A and Kubat B. The needle in the haystack: Histology of post-mortem computed tomography guided biopsies versus autopsy derived tissue. Forensic Sci Int. 2019;302:109882.

https://doi.org/10.1016/j.forsciint.2019.109882

- Aghayev E, Thali MJ, Sonnenschein M, Jackowski C, Dirnhofer R and Vock P. Post-mortem tissue sampling using computed tomography guidance. Forensic Sci Int. 2007;166(2-3):199-203. https://doi.org/10.1016/j.forsciint.2006.05.035
- 16. Huston BM, Malouf NN and Azar HA. Percutaneous needle autopsy sampling. Mod Pathol. 1996;9(12):1101-1107.
- Blokker BM, Wagensveld IM, Weustink AC, Oosterhuis JW and Hunink MG. Non-invasive or minimally invasive autopsy compared to conventional autopsy of suspected natural deaths in adults: A systematic review. Eur Radiol. 2016;26(4): 1159-1179.

https://doi.org/10.1007/s00330-015-3908-8

 Bolliger SA, Filograna L, Spendlove D, Thali MJ, Dirnhofer S and Ross S. Postmortem imaging-guided biopsy as an adjuvant to minimally invasive autopsy with CT and postmortem angiography: A feasibility study. AJR Am J Roentgenol. 2010;195(5): 1051-1056.

https://doi.org/10.2214/AJR.10.4600

 Brook OR, Piper KG, Mercado NB, Gebre MS, Barouch DH, Busman-Sahay K, et al. Feasibility and safety of ultrasoundguided minimally invasive autopsy in COVID-19 patients. Abdom Radiol (NY). 2021;46(3):1263-1271.

https://doi.org/10.1007/s00261-020-02753-7

 Duarte-NetoAN, de Almeida Monteiro RA, Johnsson J, Cunha MD, Pour SZ, Saraiva AC, et al. Ultrasound-guided minimally invasive autopsy as a tool for rapid post-mortem diagnosis in the 2018 Sao Paulo yellow fever epidemic: Correlation with conventional autopsy. PLoS Negl Trop Dis. 2019;13(7):e0007625. https://doi.org/10.1371/journal.pntd.0007625

- Fariña J, Millana C, Fdez-Aceñero MJ, Furió V, Aragoncillo P, Martín VG, et al. Ultrasonographic autopsy (echopsy): A new autopsy technique. Virchows Arch. 2002;440(6):635-639. https://doi.org/10.1007/s00428-002-0607-z
- West M and Chomet B. An evaluation of needle necropsies. Am J Med Sci. 1957;234(5):554-560 passim. https://doi.org/10.1097/00000441-195711000-00007
- Khare P, Gupta R, Ahuja M, Khare N, Agarwal S and Bansal D. Prevalence of lung lesions at autopsy: A histopathological study. J Clin Diagn Res. 2017;11(5):EC13-EC16. https://doi.org/10.7860/JCDR/2017/24747.9827
- Jagadish TM, Kodiatte TA, Malligere-Lingaiah HK and Jayaramaiah K. Histomorphological lung changes and cause of death correlation: An autopsy based study in a tertiary care centre. J Clin Diagn Res. 2019;13(6):EC10-EC15. https://doi.org/10.7860/JCDR/2019/41472.12929
- Pathak A and Mangal HM. Histo-pathology examination in medico-legal autopsy pros and cons. J Indian Acad Forensic Med. 2010;32:128-131.
- Kaur B, Gupta RK, Singh H, Aggarwal A, Kundal RK, Anand G, et al. Histopathological pattern of lungs on post-mortem specimen - A study of 100 cases. Ann Int Med Dent Res. 2017;3:PT1-PT6.
- Bhagat R, Singh S and Kumar V. Histopathological spectrum of liver diseases in autopsy cases. J Med Sci Clin Res. 2019;7(7):467-471.

https://doi.org/10.18535/jmscr/v7i7.85

- Patel PR, Patel RD, Tailor HJ and Hathila RN. Incidental findings in autopsy examination of liver: A study at tertiary care hospital. Int J Community Med Public Health. 2017;3(3):697-709. https://doi.org/10.18203/2394-6040.ijcmph20160635
- Singh S, Bhushan R, Agarwal K, Chhikara A and Anand A. Autopsy finding in lung and liver: A histopathological study. Natl J Lab Med. 2019;8(1):7-11.

https://doi.org/10.7860/NJLM/2019/40077:2330

 Alagarsamy J, Muthureddy Y and Yadav NS. Incidentally discovered liver diseases-An autopsy study of fifty cases. Int J Sci Res. 2014;3:1330-1332.

Authors Contribution:

MR- Concepts, design, intellectual content, collection of data and analysis, literature search, manuscript preparation; LP- Concepts, data analysis, manuscript review; NU- Concepts, data analysis, manuscript review; SS- Concepts and title.

Work attributed to:

Government Medical College Kottayam, Kerala, India.

Orcid ID:

Minnu Roy - [©] https://orcid.org/0009-0001-5069-2012 Lekshmidevi P - [©] https://orcid.org/0009-0005-3976-1506 Neetha Unnikrishnan - [©] https://orcid.org/0009-0003-7322-2456 Sankar S - [©] https://orcid.org/0000-0002-5707-6423

Source of Support: Nil, Conflicts of Interest: None declared.